UNIVERSITY^{OF} BIRMINGHAM University of Birmingham Research at Birmingham

Metabolic therapy with PEG-arginase induces a sustained complete remission in immunotherapy-resistant melanoma

De Santo, Carmela; Cheng, Paul; Beggs, Andrew; Egan, Sharon; Bessudo, Alberto; Mussai, Francis

DOI: 10.1186/s13045-018-0612-6

License: Creative Commons: Attribution (CC BY)

Document Version Publisher's PDF, also known as Version of record

Citation for published version (Harvard):

De Santo, C, Cheng, P, Beggs, A, Egan, S, Bessudo, A & Mussai, F 2018, 'Metabolic therapy with PEGarginase induces a sustained complete remission in immunotherapy-resistant melanoma', *Journal of Hematology and Oncology*, vol. 11, 68. https://doi.org/10.1186/s13045-018-0612-6

Link to publication on Research at Birmingham portal

General rights

Unless a licence is specified above, all rights (including copyright and moral rights) in this document are retained by the authors and/or the copyright holders. The express permission of the copyright holder must be obtained for any use of this material other than for purposes permitted by law.

•Users may freely distribute the URL that is used to identify this publication.

•Users may download and/or print one copy of the publication from the University of Birmingham research portal for the purpose of private study or non-commercial research.

•User may use extracts from the document in line with the concept of 'fair dealing' under the Copyright, Designs and Patents Act 1988 (?) •Users may not further distribute the material nor use it for the purposes of commercial gain.

Where a licence is displayed above, please note the terms and conditions of the licence govern your use of this document.

When citing, please reference the published version.

Take down policy

While the University of Birmingham exercises care and attention in making items available there are rare occasions when an item has been uploaded in error or has been deemed to be commercially or otherwise sensitive.

If you believe that this is the case for this document, please contact UBIRA@lists.bham.ac.uk providing details and we will remove access to the work immediately and investigate.

CASE REPORT

Open Access



Metabolic therapy with PEG-arginase induces a sustained complete remission in immunotherapy-resistant melanoma

Carmela De Santo^{1†}, Paul Cheng^{2†}, Andrew Beggs³, Sharon Egan⁴, Alberto Bessudo⁵ and Francis Mussai^{1*}

Abstract

Background: Metastatic melanoma is an aggressive skin cancer with a poor prognosis. Current treatment strategies for high-stage melanoma are based around the use of immunotherapy with immune checkpoint inhibitors such as anti-PDL1 or anti-CTLA4 antibodies to stimulate anti-cancer T cell responses, yet a number of patients will relapse and die of disease. Here, we report the first sustained complete remission in a patient with metastatic melanoma who failed two immunotherapy strategies, by targeting tumour arginine metabolism.

Case presentation: A 65-year-old patient with metastatic melanoma who progressed through two immunotherapy strategies with immune checkpoint inhibitor antibodies was enrolled in a phase I study (NCT02285101) and treated with 2 mg/kg intravenously, weekly pegylated recombinant arginase (BCT-100). The patient experienced no toxicities > grade 2 and entered a complete remission which is sustained for over 30 months. RNA-sequencing identified a number of transcriptomic pathway alterations compared to control samples. The tumour had absent expression of the recycling enzymes argininosuccinate synthetase (ASS) and ornithine transcarbamylase (OTC) indicating a state of arginine auxotrophy, which was reconfirmed by immunohistochemistry, and validation in a larger cohort of melanoma tumour samples.

Conclusions: Targeting arginine metabolism with therapeutic arginase in arginine auxotrophic melanoma can be an effective salvage for the treatment of patients who fail immunotherapy.

Keywords: Arginase, Melanoma, Immunotherapy, Metabolism, BCT-100

Background

Melanoma is an aggressive skin malignancy with increasing incidence, particularly among young adults. The identification of metastatic disease in lymph nodes or viscera at diagnosis is a poor prognostic factor [1]. Melanoma is well recognised as having a unique interaction with the immune response, both in terms of mechanisms of immune escape but also as a source of novel target antigens for the development of immune therapies [2]. Current treatment strategies for high-stage melanoma are based around the use of immunotherapy with immune checkpoint inhibitors such as anti-PDL1 or anti-CTLA4 antibodies to stimulate anti-cancer T cell

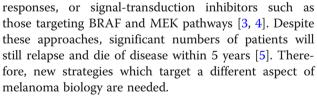

Arginine is a semi-essential amino acid that is catabolised by tumour cell arginase I (ARGI) and II (ARGII) enzymes and nitric oxide synthetase (NOS2) into metabolites essential for cell proliferation, protein production and cell signalling [6]. However, defects in the expression of the arginine recycling enzymes ornithine transcarbamylase (OTC) and argininosuccinate synthetase (ASS) can result in a dependence of cancer cells on extracellular sources of arginine for survival [7].

The PEGylated recombinant human arginase, BCT-100, catabolises arginine into ornithine and urea [8]. Therapeutic administration leads to a systemic depletion

© The Author(s). 2018 **Open Access** This article is distributed under the terms of the Creative Commons Attribution 4.0 International License (http://creativecommons.org/licenses/by/4.0/), which permits unrestricted use, distribution, and reproduction in any medium, provided you give appropriate credit to the original author(s) and the source, provide a link to the Creative Commons license, and indicate if changes were made. The Creative Commons Public Domain Dedication waiver (http://creativecommons.org/publicdomain/zero/1.0/) applies to the data made available in this article, unless otherwise stated.



^{*} Correspondence: francis.mussai@nhs.net

[†]Equal contributors

¹Institute of Immunology and Immunotherapy, University of Birmingham, Birmingham, UK

Full list of author information is available at the end of the article

of arginine in the blood and tissues providing a new approach to target cancer metabolism [9]. BCT-100 has shown safety and activity in patients treated with advanced hepatocellular carcinoma in early phase clinical trials [10]. Grade 3 serious adverse events (SAE) attributable to BCT-100 in these liver patients were limited to transaminitis or tumour pain in up to 15% of patients. Preclinical studies support the rationale for recombinant arginase therapy in melanoma; however, targeting arginine metabolism has not yet been considered an approach after failure of immunotherapy [11]. Here, we report a durable complete response by BCT-100 Arginase, in a patient with multiple recurrent melanoma lesions.

Case presentation

A 65-year-old Caucasian male, a cigarette smoker of 50 pack-years, presented with dysphasia. A computed tomography (CT) revealed two 2 cm lesions in the left parietal lobe and bilateral enlarged axillary lymph nodes, with multiple pleural infiltrates in both lung apices, diaphragms and mediastinum. The patient previously had multiple pigmented skin lesions excised which were reported to be malignant. The brain lesions were completely excised and found to be vimentin and S100 positive on immunohistochemistry, confirming the diagnosis of malignant melanoma. The patient had no actionable BRAF V600E mutations (wild-type).

The patient was initially treated with anti-CTLA4 antibody (Ipilimumab) for 3 months achieving a best response of stable disease, before progression of his chest lesions. He was then treated with anti-PDL1 antibody (pembrolizumab) for 2 months. The best response attained was a partial response; however, he went on to develop increasing pleural and axillary disease (Fig. 1a). Following a 3month wash-out period, the patient consented to the clinical trial of BCT-100 therapy (NCT02285101).

Arginase (BCT-100) therapy was initiated at the established Recommended Phase II Dose (2 mg/kg intravenously weekly) that induces a persistent depletion in systemic arginine to $< 8 \mu$ M. CT evaluation (week 13) revealed a partial response in all pleuralbased lesions and therapy was continued. Restaging 20 weeks after the first dose of BCT-100 dramatically revealed a complete remission with clearance of all pleural-based and axillary disease. Thirty months from commencement of BCT-100, the patient remains on weekly dosing and in radiologically confirmed complete remission at all sites of disease (Fig. 1b). BCT-100 has been well tolerated with the patient experiencing only nausea, skin rash and diarrhoea, which were not deemed drug-related. He had no dysphasia since excision of the brain lesions. He continues to tolerate treatment with no SAEs greater than grade II.

Tumour tissue from the relapse surgery was evaluated by RNA-sequencing and compared to a control dataset obtained from the Genetic Expression Omnibus (GSE20156). Volcano plot shows significant differential expression between the melanoma patient treated and the control cohort (Fig. 1c). The 30 top differentially expressed genes are shown in Fig. 1d. Specific analysis of the arginine metabolic pathway identified that the tumour had relatively higher expression of arginase II catabolic enzyme to control melanomas. Expression of the recycling enzymes ASS and OTC expression were extremely low in all samples (Fig. 1e). Immunohistochemistry confirmed the almost complete absence of ASS and OTC enzymes, consistent with a state of arginine auxotrophy that defines sensitivity to arginase therapy (Fig. 1f). Interrogation of a further 44 samples of metastatic melanomas held with the R2: Genomics Analysis and Visualization Platform (http://r2.amc.nl) confirms the majority of tumours have lower OTC than ASS expression (Fig. 1g).

Discussion and conclusions

This is the first report of a complete response in a metastatic melanoma patient treated with arginine deprivation therapy, notably in the setting of prior immunotherapy failure. The activity of PEGylated recombinant arginase has been reported to inhibit melanoma proliferation in S and G2/M phase and induce apoptosis in in vitro. Growth of melanoma cell line xenografts was significantly inhibited [11]. Among other tumour types, BCT-100 has demonstrated preclinical activity, and clinical responses have been seen in two clinical trials in adults with advanced hepatocellular carcinoma (HCC) [9, 10, 12]. The patient experienced no drug limiting toxicity or immunogenicity even after more than 2 years of weekly treatment. Identification of patients who are likely to respond to arginase therapy is a key challenge. The arginine recycling cascade is composed at the cellular level of the enzymes ASS, OTC and ASL, and expression determines cellular arginine auxotrophism [6]. Despite ASS or OTC having variable expression in a range of solid and haematological tumours, no ASL negative tumour cells have been described. Classically arginine depleting therapies such as pegylated arginine deiminase or BCT-100 are most effective when one or more of the enzymes have low or absent expression [8, 13]. Interestingly, BCT-100 also has activity against tumours which express both ASS and OTC, unlike ADI-PEG, suggesting differences in their modes of action or other intracellular pathways are contributing to determine cell fate [7, 9, 10, 12].

The transcriptional profile (as demonstrated by the heatmap in Fig. 1d) is completely different to that of a representative population of melanomas, suggesting that there may be distinct changes in this patients' melanoma. Analysis of

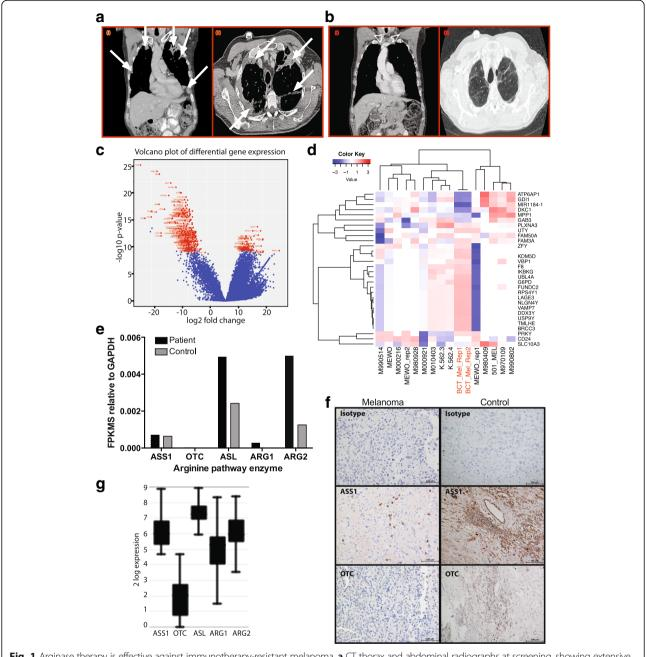

Fig. 1 Arginase therapy is effective against immunotherapy-resistant melanoma. **a** CT thorax and abdominal radiographs at screening, showing extensive apical, pleural and diaphragmatic disease, in axial and coronal reconstructions and **b** complete remission in axial and coronal reconstructions. Radiographs were reported according to RECIST criteria. **c** Volcano plot of differential expression between complete responder melanoma and melanoma cohort. Red dots indicate significantly differential expression (BF > 10). Gene names shown. **d** Heatmap of top 30 differentially expressed genes via RNA-seq between BCT-100 responsive melanoma (BCT-Mel, *n* = 2 repeats, red) and control cohort (consisting of melanoma cell lines MEWO, 501_MEL and eight primary cell cultures from stage IV melanomas) as listed on the X-axis. **e** Expression of arginine pathway genes in patient and control samples, expressed relative to GAPDH. **f** Representative immunohistochemistry of patient's tumour showing background staining (top), ASS (1:5000, dilution - middle) and OTC (1:5000 dilution bottom). Positive control staining on a neuroblastoma tumour shown for comparison. **g** Expression of arginine pathway enzymes in 44 samples of metastatic melanomas held with the R2: Genomics Analysis and Visualization Platform (http://r2.amc.nl)

the patient's tumour and control melanomas highlighted low ASS and OTC expression consistent with the paradigm that the absence of these enzymes renders tumour cells susceptible to arginine deprivation. Thus, melanomas may be broadly sensitive to arginine deprivation, and selection of patients based on ASS and OTC expression could be considered at screening in future clinical trials of arginase therapy with BCT-100. Interestingly, BCT-100 has demonstrated preclinical activity against melanoma cancer cells. Future translational studies on melanoma patients will investigate the threshold of ASS and OTC expression, and non-canonical pathways that could lead to resistance against arginase therapy.

Immunotherapy, notably immune checkpoint inhibitors, has heralded a sea-change in the management of adult malignancies, particularly in melanoma. However, many patients are still not cured even after addition of standard chemotherapy drugs or small molecule inhibitors to treatment regimens. Arginase therapy could see the advent of metabolic treatments for melanoma, following the longstanding success of targeting tumour metabolism in paediatric malignancies with drugs such as PEG-asparaginase and methotrexate. Importantly, the promising lack of toxicity of arginase therapy could allow this type of approach to be used in patients with significant co-morbidities which are frequently present in adult and elderly populations. In particular, BCT-100's low toxicity profile has allowed for long-term administration with continued efficacy, compared to ADI-PEG or AEB1102 for which concerns over immunogenicity that result in allergic reactions or neutralising antibody development, or lack of activity have limited their use [9, 10, 13]. Indeed in a phase I/II trial of PEG-arginine deiminase in 31 patients with advanced, previously treated melanomas, no objective responses were seen and arginine depletion occurred only transiently [14]. In a phase I trial of AEB1102 which included nine patients with relapsed melanoma post immunotherapy with immune checkpoint inhibitors, the best response achieved was in one patient with stable disease (7 progressive disease, 1 unknown) [15]. The case also highlights the potential that initial priming of the immune response with anti-CTLA-4/ PD-1 checkpoint inhibitor antibodies may work in concert with subsequent BCT-100 in the setting of melanoma.

In conclusion, BCT-100 PEGylated recombinant human arginase led to a sustained and well-tolerated complete remission of a metastatic melanoma that failed prior immunotherapy, with the identification that tumour ASS and OTC expression could help future patient selection.

Acknowledgements

The authors would like to thank all members of the study team, the patient and their family.

Funding

This paper is supported by grants from Cancer Research UK.

Availability of data and materials

RNA sequencing

RNA was derived from the FFPE melanoma sections via extraction with the Qiagen RNEasy FFPE tissue kit. Extracted RNA was quantified using Qubit flourimetry. Library preparation was performed using Illumina TruSeq mRNA library preparation kit and sequenced on an Illumina NextSeq 500. A control dataset was obtained from the Gene Expression Omnibus (accession no. GSE20156) consisting of three replicates of the melanoma cell line MeWo, the melanoma cell line 501Mel, the control leukaemia cell line K562 and

eight primary melanoma cell cultures from stage 4 tumours. Aligned BAM files were processed using *FeatureCounts*, and then gene centric RPKM were used to constructed a heatmap using sample and gene level unsupervised hierarchical clustering using *heatmap2*. Data is shown in the figure. *Validation cohort*

We analysed transcriptomic data from an additional n = 44 metastatic melanoma patients held within the R2: Genomics Analysis and Visualization Platform (http://r2.amc.nl). Patients were aged 30–92 years of age and diagnosed with metastatic melanoma. Patients were followed after resection of the metastatic lesion. Patients were treated with surgery (100%), chemotherapy (32%), radiotherapy (24%) and immunotherapy (13%). Patients were stage I (18%), II (29%), III (47%) or IV (3%) at initial presentation. Full characteristics are reported here [16].

Immunohistochemistry

Paraffin-embedded tissue sections were deparaffinised and rehydrated. Antigen retrieval was performed in 10 mM sodium citrate, 0.05% Tween 20 and pH 6.0 using a Tefal mini-compact steamer. Staining with anti-human argininosuccinate synthase (ASS; Atlas) and anti-human ornithine transcarbamylase (OTC; Atlas) is done using the Novolink Polymer Detection System (RE7280-K, Leica). Primary antibody incubations were carried out overnight at 4 °C, and tissue sections counterstained with haematoxylin and mounted in DPX (WR). To assess nonspecific staining, the samples were similarly treated, but in the absence of the primary antibodies or rabbit IgG (Vector Labs Peterborough UK).

Authors' contributions

PC, FM and CDS designed the study, performed research, analysed data and wrote the manuscript. FM additionally secured ethical approval for the study. AB identified, consented and treated the patient as principal investigator. AB and SE performed research. All authors read and approved the final manuscript.

Ethics approval and consent to participate

In accordance with the Declaration of Helsinki, patient samples were obtained after written, informed consent. South Central-Hampshire Regional Ethics Committee (10/H0501/39) and local hospital trust research approval for the study was granted.

Consent for publication

The patient and study members have provided consent for publication.

Competing interests

The authors declare that they have no competing interests.

Publisher's Note

Springer Nature remains neutral with regard to jurisdictional claims in published maps and institutional affiliations.

Author details

¹Institute of Immunology and Immunotherapy, University of Birmingham, Birmingham, UK. ²Bio-cancer Treatment International, Ltd., Shatin, Hong Kong. ³Institute of Cancer and Genomic Sciences, University of Birmingham, Birmingham, UK. ⁴School of Veterinary Medicine and Science, University of Nottingham, Sutton Bonington Campus, Sutton Bonington, UK. ⁵Scripps Memorial Hospital, Encinitas, CA, USA.

Received: 14 March 2018 Accepted: 2 May 2018 Published online: 18 May 2018

References

- Gershenwald JE, Scolyer RA, Hess KR. Melanoma of the skin. In: Amin MB, Edge S, Greene F, Byrd DR, Brookland RK, Washington MK, et al., editors. AJCC cancer staging manual. New York: Springer International Publishing; 2017. p. 563–85.
- De Santo C, Arscott R, Booth S, Karydis I, Jones M, Asher R, et al. Invariant NKT cells modulate the suppressive activity of IL-10-secreting neutrophils differentiated with serum amyloid A. Nat Immunol. 2010;11(11):1039–46.
- Weber J, Mandala M, Del Vecchio M, Gogas HJ, Arance AM, Cowey CL, et al. Adjuvant nivolumab versus ipilimumab in resected stage III or IV melanoma. N Engl J Med. 2017;377(19):1824–35.
- Long GV, Weber JS, Infante JR, Kim KB, Daud A, Gonzalez R, et al. Overall survival and durable responses in patients with BRAF V600-mutant metastatic melanoma receiving dabrafenib combined with trametinib. J Clin Oncol. 2016; 34(8):871–8.

- Maio M, Grob JJ, Aamdal S, Bondarenko I, Robert C, Thomas L, et al. Fiveyear survival rates for treatment-naive patients with advanced melanoma who received ipilimumab plus dacarbazine in a phase III trial. J Clin Oncol. 2015;33(10):1191–6.
- Fultang L, Vardon A, De Santo C, Mussai F. Molecular basis and current strategies of therapeutic arginine depletion for cancer. Int J Cancer. 2016; 139(3):501–9.
- Mussai F, Egan S, Higginbotham-Jones J, Perry T, Beggs A, Odintsova E, et al. Arginine dependence of acute myeloid leukemia blast proliferation: a novel therapeutic target. Blood. 2015;125(15):2386–96.
- Cheng PN, Lam TL, Lam WM, Tsui SM, Cheng AW, Lo WH, et al. Pegylated recombinant human arginase (rhArg-peg5,000mw) inhibits the in vitro and in vivo proliferation of human hepatocellular carcinoma through arginine depletion. Cancer Res. 2007;67(1):309–17.
- Yau T, Cheng PN, Chan P, Chan W, Chen L, Yuen J, et al. A phase 1 doseescalating study of pegylated recombinant human arginase 1 (Peg-rhArg1) in patients with advanced hepatocellular carcinoma. Investig New Drugs. 2013;31(1):99–107.
- Yau T, Cheng PN, Chan P, Chen L, Yuen J, Pang R, et al. Preliminary efficacy, safety, pharmacokinetics, pharmacodynamics and quality of life study of pegylated recombinant human arginase 1 in patients with advanced hepatocellular carcinoma. Investig New Drugs. 2015;33(2):496–504.
- Lam TL, Wong GK, Chow HY, Chong HC, Chow TL, Kwok SY, et al. Recombinant human arginase inhibits the in vitro and in vivo proliferation of human melanoma by inducing cell cycle arrest and apoptosis. Pigment Cell Melanoma Res. 2011;24(2):366–76.
- De Santo C, Booth S, Vardon A, Cousins A, Tubb V, Perry T, et al. The arginine metabolome in acute lymphoblastic leukemia can be targeted by the pegylated-recombinant arginase I BCT-100. Int J Cancer. 2017; 142(7):1490–502.
- Szlosarek K, Steel JP, Nolan L, Gilligan D, Taylor P, Spicer J, et al. Arginine deprivation with pegylated arginine deiminase in patients with argininosuccinate synthetase 1-deficient malignant pleural mesothelioma: a randomised clinical trial. JAMA Oncol. 2017;3(1):58–66.
- Ott PA, Carvajal RD, Pandit-Taskar N, Jungbluth AA, Hoffman EW, Wu BW, et al. Phase I/II study of pegylated arginine deiminase (ADI-PEG 20) in patients with advanced melanoma. Investig New Drugs. 2013;31(2):425–34.
- Rasco D, Eckhardt S, Davar D, Lewis K, Lara-Guerra H., Alters E. et al. Phase I dose escalation trial of pegzilarginase in patients with advanced solid tumours. AACR Abstract CT030/23. http://www.abstractsonline.com/pp8/ #I/4562/presentation/11181.
- Bogunovic D, O'Neill DW, Belitskaya-Levy I, Vacic V, Yu YL, Adams S, et al. Immune profile and mitotic index of metastatic melanoma lesions enhance clinical staging in predicting patient survivial. Proc Natl Acad Sci U S A. 2009;106(48):20429–34.

Ready to submit your research? Choose BMC and benefit from:

- fast, convenient online submission
- thorough peer review by experienced researchers in your field
- rapid publication on acceptance
- support for research data, including large and complex data types
- gold Open Access which fosters wider collaboration and increased citations
- maximum visibility for your research: over 100M website views per year

At BMC, research is always in progress.

Learn more biomedcentral.com/submissions

