

Single-centre review of the management of intra-thoracic oesophageal perforation in a tertiary oesophageal unit

Charalampakis, Vasileios; Cardoso, Victor Roth; Sharples, Alistair; Khalid, Maha; Dickerson, Luke; Wiggins, Tom; Gkoutos, Georgios V; Tucker, Olga; Super, Paul; Richardson, Martin; Nijjar, Rajwinder; Singhal, Rishi

DOI:

[10.1007/s00464-022-09682-0](https://doi.org/10.1007/s00464-022-09682-0)

License:

Creative Commons: Attribution (CC BY)

Document Version

Publisher's PDF, also known as Version of record

Citation for published version (Harvard):

Charalampakis, V, Cardoso, VR, Sharples, A, Khalid, M, Dickerson, L, Wiggins, T, Gkoutos, GV, Tucker, O, Super, P, Richardson, M, Nijjar, R & Singhal, R 2022, 'Single-centre review of the management of intra-thoracic oesophageal perforation in a tertiary oesophageal unit: paradigm shift, short- and long-term outcomes over 15 years', *Surgical endoscopy*. <https://doi.org/10.1007/s00464-022-09682-0>

[Link to publication on Research at Birmingham portal](#)

General rights

Unless a licence is specified above, all rights (including copyright and moral rights) in this document are retained by the authors and/or the copyright holders. The express permission of the copyright holder must be obtained for any use of this material other than for purposes permitted by law.

- Users may freely distribute the URL that is used to identify this publication.
- Users may download and/or print one copy of the publication from the University of Birmingham research portal for the purpose of private study or non-commercial research.
- User may use extracts from the document in line with the concept of 'fair dealing' under the Copyright, Designs and Patents Act 1988 (?)
- Users may not further distribute the material nor use it for the purposes of commercial gain.

Where a licence is displayed above, please note the terms and conditions of the licence govern your use of this document.

When citing, please reference the published version.

Take down policy

While the University of Birmingham exercises care and attention in making items available there are rare occasions when an item has been uploaded in error or has been deemed to be commercially or otherwise sensitive.

If you believe that this is the case for this document, please contact UBIRA@lists.bham.ac.uk providing details and we will remove access to the work immediately and investigate.



Single-centre review of the management of intra-thoracic oesophageal perforation in a tertiary oesophageal unit: paradigm shift, short- and long-term outcomes over 15 years

Vasileios Charalampakis^{1,6} · Victor Roth Cardoso^{2,3} · Alistair Sharples⁷ · Maha Khalid¹ · Luke Dickerson⁸ · Tom Wiggins¹ · Georgios V. Gkoutos^{2,3,4,5} · Olga Tucker¹ · Paul Super¹ · Martin Richardson¹ · Rajwinder Nijjar¹ · Rishi Singhal^{1,9}

Received: 1 March 2022 / Accepted: 25 September 2022
© The Author(s) 2022

Abstract

Background Oesophageal perforation is an uncommon surgical emergency associated with high morbidity and mortality. The timing and type of intervention is crucial and there has been a major paradigm shift towards minimal invasive management over the last 15 years. Herein, we review our management of spontaneous and iatrogenic oesophageal perforations and assess the short- and long-term outcomes.

Methods We performed a retrospective review of consecutive patients presenting with intra-thoracic oesophageal perforation between January 2004 and Dec 2020 in a single tertiary hospital.

Results Seventy-four patients were identified with oesophageal perforations: 58.1% were male; mean age of 68.28 ± 13.67 years. Aetiology was spontaneous in 42 (56.76%), iatrogenic in 29 (39.2%) and foreign body ingestion/related to trauma in 3 (4.1%). The diagnosis was delayed in 29 (39.2%) cases for longer than 24 h. There was change in the primary diagnostic modality over the period of this study with CT being used for diagnosis for 19 of 20 patients (95%). Initial management of the oesophageal perforation included a surgical intervention in 34 [45.9%; primary closure in 28 (37.8%), resection in 6 (8.1%)], endoscopic stenting in 18 (24.3%) and conservative management in 22 (29.7%) patients. On multivariate analysis, there was an effect of pathology (malignant vs. benign; $p=0.003$) and surgical treatment as first line ($p=0.048$) on 90-day mortality. However, at 1-year and overall follow-up, time to presentation (≤ 24 h vs. > 24 h) remained the only significant variable ($p=0.017$ & $p=0.02$, respectively).

Conclusion Oesophageal perforation remains a condition with high mortality. The paradigm shift in our tertiary unit suggests the more liberal use of CT to establish an earlier diagnosis and a higher rate of oesophageal stenting as a primary management option for iatrogenic perforations. Time to diagnosis and management continues to be the most critical variable in the overall outcome.

Keywords Oesophageal perforation · Iatrogenic perforation · Boerhaave's

Oesophageal perforation is a surgical emergency and is associated with high morbidity and mortality with patients

presenting at all hospitals and endoscopy departments. The increasing use of therapeutic endoscopy has resulted in a rise in the incidence of oesophageal perforation and these iatrogenic perforations now outnumber the more classical, spontaneous perforations (Boerhaave's) in most recent series [1–3]. Historically, mortality rates of 13–24% have been reported with this rising further in delayed diagnosis [1–5]. There is no uniform treatment strategy sufficient to deal with all cases [6]. The choice of treatment varies depending on the aetiology of the perforation, the location and extent of the defect, the general condition of the patient, the time to presentation and local surgical expertise. The time interval

Vasileios Charalampakis and Victor Roth Cardoso have contributed equally to this work.

Rajwinder Nijjar and Rishi Singhal have contributed equally to this work.

✉ Rishi Singhal
singhal_rishi@hotmail.com

Extended author information available on the last page of the article

between the perforation occurring and initiation of treatment is generally considered to be the most important factor that determines morbidity and mortality [2–5].

In the UK, oesophageal surgery has evolved significantly over the last decade. The improvement in outcomes in higher volume units has driven the centralisation of oesophageal services and thus the surgical management of oesophageal perforations [7, 8]. Oesophageal surgery is now performed by specialist upper gastrointestinal (UGI) surgeons rather than thoracic surgeons, as might have been the case in the past [7, 8].

A number of case series of the management of this condition have been previously published in the literature but only a few of these have been in the last decade and therefore do not necessarily reflect modern practice in a tertiary referral centre [1, 2, 5]. Much of the focus in recent years has been on the use of endoscopic stenting techniques and a number of studies have demonstrated good results using these techniques [9–12].

The aim of this study was to review our experience of managing this difficult condition in a large tertiary centre, highlighting the effect of early referral and management and reflect on the transition in the management of oesophageal perforation towards a care provided by specialised team of gastrointestinal surgeons coupled with access to minimally invasive options.

Materials and methods

This was a single-centre, retrospective clinical review of consecutive patients treated for a perforation of the intra-thoracic oesophagus between January 2004 and December 2020. Data were collected from electronic and paper clinical records and included demographic data, method and timing of diagnosis, aetiology and location of the perforation, managing speciality, subsequent treatment, morbidity and mortality, and length of hospital stay (LOS). Data were collated for 90-day, 1-year and overall outcomes. All patients had at least 12 months of follow-up data. Iatrogenic injuries of the intra-thoracic oesophagus incurred during endoscopic procedures were included. Patients with purely cervical or abdominal perforations were excluded. Patients suffering from an anastomotic leak or an iatrogenic perforation following an open, laparoscopic or thoracoscopic surgical procedure were also excluded. This was an audit of outcomes and thus formal ethical approval was not required (<http://www.hra-decisiontools.org.uk/research/>). The audit was registered at Birmingham Heartlands Hospital, UK (ID number: 5197).

Continuous data were presented as mean \pm standard deviation. Independent *t* test or Mann–Whitney *U* test was used to examine differences between continuous variables depending on data distribution. Chi-Square test/ Fisher's

exact test were used to compare categorical variables. Statistical analyses were performed in R. Hazard ratio were used to compare the probability of events. Survival analysis was performed using the *survival* package, data visualisation using *ggplot2* [13–15].

Results

Demographics

Seventy-four patients were diagnosed with an intra-thoracic oesophageal perforation during the study period that satisfied all inclusion criteria. The detailed characteristics of the cohort are shown in Table 1. Forty-three patients (58.1%) were male and the mean age of the cohort was

Table 1 Characteristics of the included cases

	Number (%)
Gender	
Male	43 (58.1)
Female	31 (41.8)
Median age	69
In-hospital mortality	20 (27)
Mean LOS (days)	42.56 \pm 31.12
Speciality of care	
Thoracic	35 (47.3)
UGI	36 (48.6)
UGI + Thoracic	3 (4.1)
Location	
Upper	8
Mid	10
Distal	56
Aetiology	
Spontaneous	41 (55.4)
Iatrogenic	29 (39.2)
Trauma	1 (1.4)
Foreign body ingestion	3 (4.1)
Oesophageal pathology	
Normal	51 (68.9)
Malignant	13 (17.6)
Benign ^a	10 (13.5)
Time to presentation	
Less than 24 h	45 (60.8)
Greater than 24 h	29 (39.2)
Management	
Surgery	34 (45.9)
Stent	18 (24.3)
Conservative	22 (29.7)

^a4 * hiatus hernia (<5 cm), 4 * reflux oesophagitis, 2 * oesophageal candidiasis

68.28 ± 13.67 years. The overall mean follow-up available was 2.88 ± 4.12 years.

Diagnosis of oesophageal perforation

Twenty-two (52.38%) of the spontaneous perforations were diagnosed within 24 h as opposed to 20 (47.6%) after 24 h. However, 22 (75.9%) of the iatrogenic perforations were diagnosed within 24 h as opposed to later 7 (24.1%).

The pre-operative diagnostic modalities included CT scan in 45 (60.8%) of cases, water-soluble contrast in 20 (27%) of cases, oesophagogastroduodenoscopy in 8 (10.8%) of cases and at surgery in one (1.4%) of cases. There was no relationship between time to diagnosis and imaging modality used ($p=0.093$). There was change in the primary diagnostic modality with CT being used for diagnosis for 19 of 20 patients (95%) after 2013 (inclusive).

Overall management

Thirty-five (47.3%) patients were managed by thoracic surgeons, 36 (48.6%) by UGI surgeons and 3 (4.1%) were under joint thoracic and UGI care. Initial management of the oesophageal perforation included surgery in 34 (45.9%; primary closure in 28 of the 34 patients and oesophageal resection in 6 patients), endoscopic stenting in 18 (24.3%) and conservative management in 22 (29.7%) patients. There was no relationship between time to diagnosis and the first line of treatment ($p=0.487$).

Further interventions were required in patients who initially underwent surgical management in the form of stent insertion (4 out of 34 patients; 11.76%), feeding gastrostomy insertion (1 patient; 2.9%), CT-guided drainage of left sub-pneumonic collection (1 patient; 2.9%) and rigid bronchoscopy, video-assisted thoracoscopic surgery, debridement and washout (1 patient; 2.9%). Similarly for patients who initially underwent stent insertion, one patient required re-stenting due to stent migration. Two patients who initially underwent a stent insertion required thoracotomy, debridement and decortication due to ongoing sepsis. Two patients initially managed conservatively subsequently required thoracotomy and primary repair due to ongoing sepsis. Of patients who required a change in treatment modality, one patient died whilst in hospital (1 of 8; 12.5%).

Effect of aetiology on management strategy

Aetiology was spontaneous in 42 (56.76%), iatrogenic in 29 (39.2%) and foreign body ingestion/related to trauma in 3 (4.1%). Fifty-one (68.9%) patients had no underlying oesophageal pathology, 13 (17.6%) patients had an associated oesophageal malignancy and 10 (13.5%) had benign pathology. The most common initial modality of

management within the spontaneous group was surgical—24 (57.1%) as opposed to the iatrogenic group where the majority underwent an endoscopic stent procedure—13 (44.8%). This difference was statistically significant ($p=0.013$; Fisher's exact test). Similarly, patients with malignant pathology were more likely to undergo a stenting procedure—7 out of 13 (53.8%). For those with benign pathology ($n=10$) stenting procedure was performed in 3 (30%), surgery in 4 (40%) and conservatively in 3 (30%). Those with a normal oesophagus ($n=51$) stenting was performed in 8 (15.7%) and surgery in 28 (54.9%). Surgery was also the most common operative modality for benign pathology/normal oesophagus ($p=0.035$; Fisher's exact test). Endoscopic perforation was more likely in a diseased oesophagus benign pathology—8 (80%) or malignant pathology—10 (76.9%) cases as compared to a normal oesophagus. This was statistically significant ($p<0.001$; Fisher's exact test).

Length of stay

The mean length of stay was 42.56 ± 31.12 days. This was not affected by time to diagnosis ($p=0.078$; Mann–Whitney *U* test) or initial treatment modality ($p=0.408$; Kruskal–Wallis test).

Mortality

In-hospital and one-year mortality was 27% ($n=20$) and 44.6% ($n=33$), respectively. One-year mortality was higher in patients who were diagnosed more than 24 h later—62.1% ($n=18/29$) as opposed to if they were diagnosed within 24 h—33.3% ($n=15/45$) ($p=0.014$). Expectantly, 1-year mortality was higher in patients with a malignant pathology—76.1% ($n=10/13$) as opposed to patients with a benign pathology or a normal oesophagus (37.7%, $n=23/61$) ($p=0.033$). Neither the aetiology of perforation ($p=0.298$) or initial management ($p=0.052$) affected one-year mortality.

On multivariate analysis (Fig. 1), there was a statistically significant effect of pathology (malignant vs. benign; $p=0.003$) and surgical treatment as first line ($p=0.048$) on 90-day mortality. However, this significance was no longer seen at 1-year or overall follow-up. Time to presentation (≤ 24 h vs. > 24 h) was the only significant variable ($p=0.017$ & $p=0.02$, respectively).

Mortality over time

There was a trend towards improvement in 90-day mortality over time ($p=0.053$). This trend became statistically significant for 1-year survival [HR = 0.9 (0.83–0.99); $p=0.028$]. Patients who presented with an oesophageal perforation prior to 2010 (not inclusive), had a higher one-year mortality

Fig. 1 Multivariate analysis to show effect of peri-operative variables on one-year survival



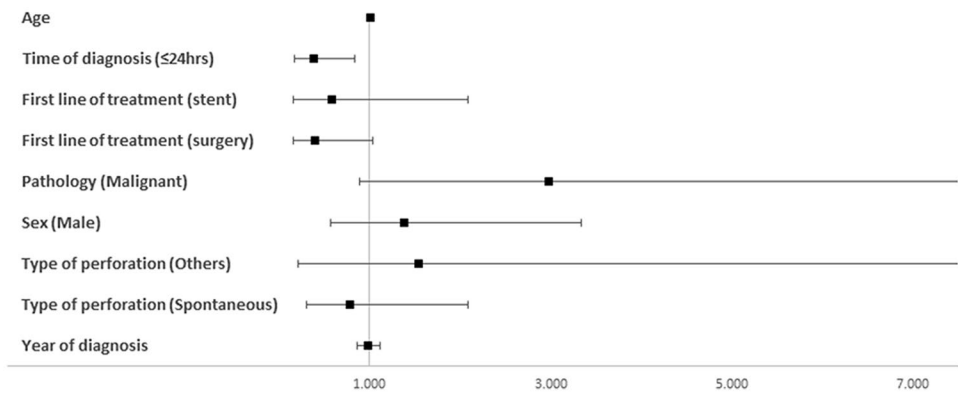

than subsequent patients [HR 2.35 (95% CI 1.15–4.79); $p=0.018$].

Survival analysis

The effect of peri-operative variables on survival is shown in Table 2. Overall mean survival was 5.09 ± 0.83 years. Mean survival for patients who were diagnosed within 24 h was 6.47 ± 1.09 years vs. 2.37 ± 0.72 years for the patients diagnosed more than 24 h following perforation. This difference was statistically significant ($p=0.01$, Fig. 2). Similarly, survival in patients with a malignant pathology was 3.27 ± 1.87 years vs. 5.55 ± 0.91 years for the patients with benign pathology. This difference was also statistically significant ($p=0.01$, Fig. 3). The treating speciality (Upper GI vs Thoracic) also did not have any effect on survival (Supplementary Fig. 1).

Discussion

The current manuscript is the largest case series of intra-thoracic oesophageal perforation to be published from the UK. The current study shows that intra-thoracic oesophageal perforation continues to be associated with high in-hospital and one-year mortality. The choice of primary diagnostic modality has changed to a CT scan over the last 15 years. There was a trend towards improvement in 90-day mortality over time and this trend became statistically significant for 1-year survival. The pathology of perforation and use of surgery as first-line treatment affect short-term survival only. However, time to diagnosis and management continues to be the only variable that affects long-term survival.

Oesophageal perforation is an uncommon and difficult condition to manage. It is associated with high morbidity and mortality, although there is evidence that outcomes have improved in recent years [2]. The most common

Table 2 Effect of peri-operative variables on survival

		Numbers	1-year Mortality (%)	Survival (years \pm SD)	P value (fisher's exact test)
Time to diagnosis	≤ 24 h	45	33.3	6.47 ± 1.09	0.01
	> 24 h	29	62	2.37 ± 0.72	
Cause	Iatrogenic	29	55.2	3.65 ± 1.11	0.15
	Spontaneous/others	45	37.7	6.02 ± 1.13	
Pathology	Normal/benign	61	37.7	5.55 ± 0.91	0.01
	Malignant	13	76.9	3.27 ± 1.87	
Year	< 2010	36	58.3	4.85 ± 1.18	0.03
	≥ 2010	38	31.6	4.64 ± 1.02	
Managing speciality	Thoracic	35	48.6	6.22 ± 1.29	0.36
	UGI	36	44.4	3.46 ± 0.86	
	UGI+ thoracic	3	0	4.74 ± 0	
Initial treatment	Conservative	22	59	4.11 ± 1.33	0.05
	Surgery	34	29.4	6.86 ± 1.36	
	Stent	18	55.6	2.06 ± 0.56	

Fig. 2 Kaplan–Meier curve comparing survival of patients diagnosed within <24 h as opposed to those diagnosed >24-h post-perforation

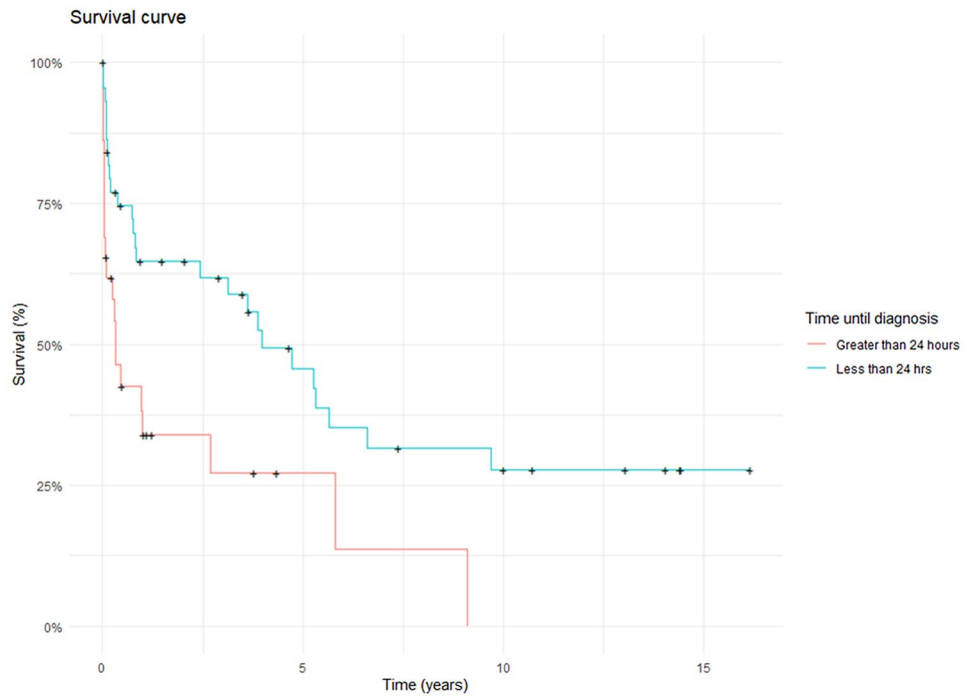

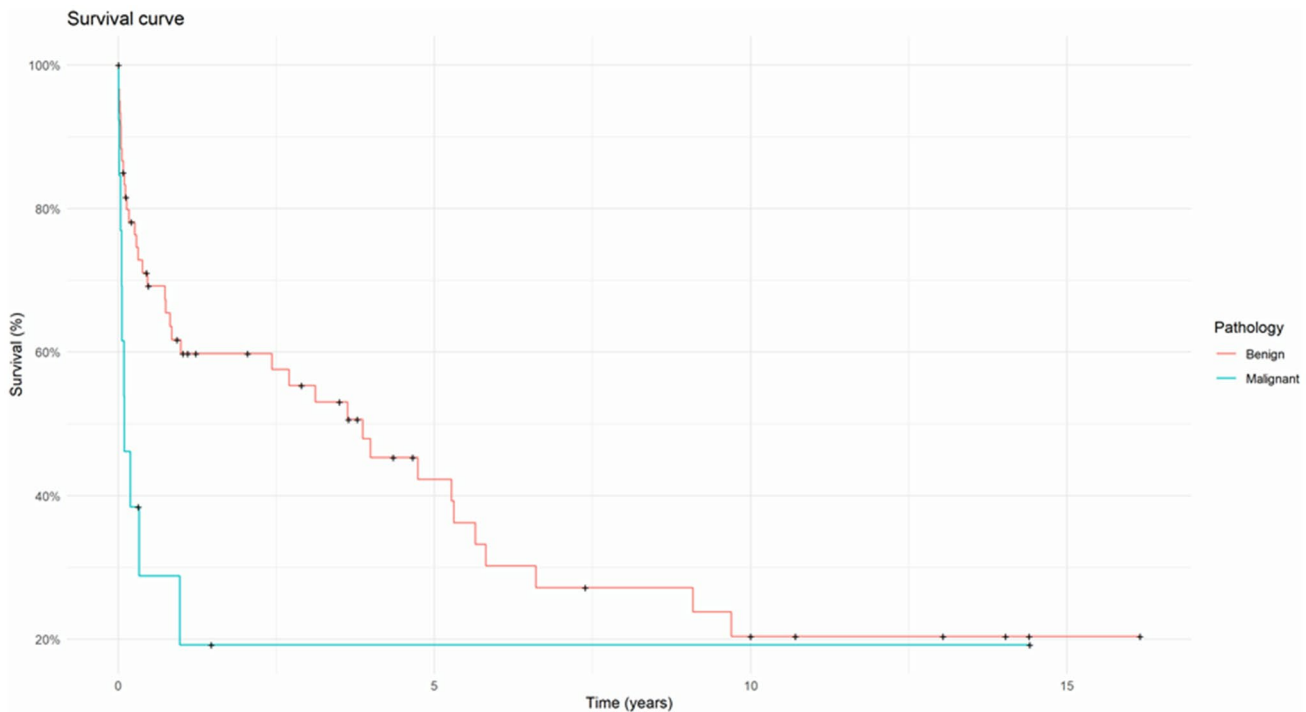

Fig. 3 Kaplan–Meier curve comparing patients with benign pathology as opposed to those with an underlying malignancy

cause of oesophageal perforation described in contemporary literature is iatrogenic due to increasing use of therapeutic endoscopic techniques such as stenting and dilatation [16]. Perforation is a rare complication of diagnostic endoscopy but is more common when therapeutic

dilatation or other modern complex endoscopic procedures are employed [17].

There are a number of factors accounting for the high mortality associated with oesophageal perforation. It is uncommon and presents often with non-specific symptoms

such as vomiting, epigastric and chest pain. A high index of suspicion is required to establish the diagnosis early as these symptoms can be attributed to a number of common pathologies. Diagnosis is often delayed and this can have a significantly deleterious impact on subsequent outcomes [2, 5]. In addition, the oesophagus is a notoriously difficult organ upon which to operate. It is relatively inaccessible, traverses three body cavities, has a fragile blood supply coupled with lack of a serosal layer. Even under optimal conditions, oesophageal surgery is associated with significant morbidity and mortality. Finally, patients who suffer this unfortunate condition are often elderly and frail and often lack the physiological reserve to tolerate the physiological impact of both the conditions and the subsequent treatment. This can be compounded by the presence of an underlying malignancy as found in 17.6% of our population.

The in-hospital mortality in the current series was 27%. This is comparable to mortality rates reported in the previous series [3, 16, 18]. Mortality rates more than doubled when the diagnosis was delayed for greater than 24 h. Mortality rates were not affected by aetiology of perforation, despite patients with iatrogenic perforations being more likely to present early. Given the importance of early diagnosis, it may be expected that thus this group should see a survival advantage over spontaneous perforations. Indeed, many other authors have demonstrated a lower mortality in patients with iatrogenic perforations [1, 16, 19]. However, the mortality in this group is likely to be increased as a result of underlying pathology. Iatrogenic perforations were more common in patients with an underlying pathology (18 of 29; 62%).

The current series has a higher number of spontaneous perforations in comparison to recent literature as it covers a period of more than 15 years and may reflect the referral pathways necessitated by centralisation of oesophageal surgery in the UK. Spontaneous perforations represent a minority of cases in most recent series [3, 16, 20].

A number of different management pathways are common in clinical practice for treating oesophageal perforations. Traditionally, surgical management has been considered the only viable option due to the almost universal mortality associated with non-surgical management in the pre-antibiotic era. Indeed, in the current series, surgical repair remains the most common management strategy. 45.9% of patients underwent initial surgical management (including six oesophagectomies) and a further 5.4% (4 of 74) required surgery after failed attempts at conservative management or endoscopic stenting. Surgery, therefore remains an important part of the management algorithm despite the increasing popularity of less invasive strategies.

Many authors have reported excellent results from primary repair of oesophageal perforation [2, 20, 21]. Good results have even been described in patients diagnosed late

[19]. The overall operative mortality (17.6%) in the current series is comparable to that reported in the literature [3, 22]. Interesting, even for patients diagnosed later than 24 h after symptom onset; mortality after surgery was 25%; less than the in-hospital mortality of 27%.

We analysed the changes in primary diagnostic modality over time. Historically, water-soluble contrast swallow oesophagogram has been considered the gold-standard diagnostic test and was used extensively in the early part of our study. However, CT has been shown to be equally, if not more effective as a diagnostic modality and offers significant advantages over the oesophagogram as it is able to identify other pathologies and to assess the extent of air and fluid collections in the mediastinum and pleural cavities [23].

The highest in-hospital mortality was seen with conservative treatment (10 of 22 patients; 45.5%). Although the successful management of iatrogenic and even spontaneous, oesophageal injuries with conservative management has been described; this approach can be associated with high morbidity and mortality. [24–27] A confounding factor is that this group might include patients who were deemed physiologically unfit for surgery due to their poor condition and/or background health.

In contrast, good results have been shown for the use of covered oesophageal stents by multiple authors [9–12]. Placement of a covered stent allows for the precise restoration of luminal integrity and will prevent further mediastinal contamination. Stents have also been used to manage spontaneous perforations but with less success [28, 29]. This is because a stent is usually not able to control established mediastinal and pleural sepsis and therefore may require a combination with a drainage procedure. This makes their use for iatrogenic perforation more promising, as mediastinal soiling is less likely in the starved patient. Moreover, iatrogenic perforations tend to be diagnosed before any major contamination occurs. In the current series, stenting was predominantly used for managing iatrogenic perforations (13 of 18 stents were placed for iatrogenic perforation) and was successful in sealing the perforation in all patients.

The provision of oesophageal surgery has changed drastically over the last decade in the UK. Oesophageal surgery is no longer performed by thoracic surgeons but instead GI surgeons, specialised in the Upper GI Tract [30]. These changes are reflected in our data. There was a notable reduction in the one-year mortality for surgical patients during the course of our study period. Similar improvements in mortality have been seen for patients undergoing elective oesophago-gastric surgery for oesophago-gastric cancer [31]. It is likely that increased specialisation and the centralisation of oesophago-gastric services has resulted in the creation of systems whereby these complex patients being managed by specialist teams who possess the necessary medical, surgical and endoscopic skills. High-volume oesophageal centres have all

diagnostic and treatment modalities readily available and so the treatment is dictated by necessity rather than availability.

This study has some limitations. It is a retrospective review from a single centre and therefore is open to data collection bias. The number of patients is small, however, oesophageal perforations are unusual and subsequently larger numbers are not easy to achieve. Also, though a higher mortality was noticed for patients with an oesophageal perforation on a background of malignancy, it was impossible to be certain of the eventual cause of death since routine follow-up imaging was not performed for these patients. On the other hand, the strength of our study is that it presents clear evidence that time to diagnosis is an important prognostic factor in long-term survival from intra-thoracic perforations. It also demonstrates a paradigm shift in the management of oesophageal perforation within the same hospital and setting, subsequently reducing other confounding factors and demonstrating the effect of specialisation and minimal invasive approach to the outcomes.

Conclusion

Oesophageal perforation remains a condition with a high mortality due to the difficulties in making an early diagnosis, the variety of underlying pathologies and the complexity of management pathways. Trends in our unit suggest that the more liberal use of CT to establish an earlier diagnosis, a higher rate of oesophageal stenting as a primary management option for iatrogenic perforations and centralisation of oesophageal services have been associated with an improvement in overall patient outcomes.

Supplementary Information The online version contains supplementary material available at <https://doi.org/10.1007/s00464-022-09682-0>.

Declarations

Disclosures Vasileios Charalampakis, Victor Roth Cardoso, Alistair Sharples, Maha Khalid, Luke Dickerson, Tom Wiggins, Georgios V. Gkoutos, Olga Tucker, Paul Super, Martin Richardson, Rajwinder Nijjar and Rishi Singhal have no conflict of interest or financial ties to disclose.

Open Access This article is licensed under a Creative Commons Attribution 4.0 International License, which permits use, sharing, adaptation, distribution and reproduction in any medium or format, as long as you give appropriate credit to the original author(s) and the source, provide a link to the Creative Commons licence, and indicate if changes were made. The images or other third party material in this article are included in the article's Creative Commons licence, unless indicated otherwise in a credit line to the material. If material is not included in the article's Creative Commons licence and your intended use is not permitted by statutory regulation or exceeds the permitted use, you will need to obtain permission directly from the copyright holder. To view a copy of this licence, visit <http://creativecommons.org/licenses/by/4.0/>.


References

- Gupta NM, Kaman L (2004) Personal management of 57 consecutive patients with esophageal perforation. *Am J Surg* 187:58–63. <https://doi.org/10.1016/j.amjsurg.2002.11.004>
- Kiernan PD, Sheridan MJ, Hettrick V, Vaughan B, Graling P (2006) Thoracic esophageal perforation: one surgeon's experience. *Dis esophagus Off J Int Soc Dis Esophagus* 19:24–30. <https://doi.org/10.1111/j.1442-2050.2006.00533.x>
- Axtell AL, Gaissert HA, Morse CR, Premkumar A, Schumacher L, Muniappan A, Ott H, Allan JS, Lanuti M, Mathisen DJ, Wright CD (2022) Management and outcomes of esophageal perforation. *Dis esophagus Off J Int Soc Dis Esophagus*. <https://doi.org/10.1093/dote/doab039>
- Jougou J, Mc Bride T, Delcambre F, Minniti A, Velly J-F (2004) Primary esophageal repair for Boerhaave's syndrome whatever the free interval between perforation and treatment. *Eur J cardiothoracic Surg Off J Eur Assoc Cardio-thoracic Surg* 25:475–479. <https://doi.org/10.1016/j.ejcts.2003.12.029>
- Kiernan PD, Sheridan MJ, Elster E, Rhee J, Collazo L, Byrnes WD, Fulcher T, Hettrick V, Vaughan B, Graling P (2003) Thoracic esophageal perforations. *South Med J* 96:158–163. <https://doi.org/10.1097/01.SMJ.0000054566.43066.B5>
- Chirica M, Kelly MD, Siboni S, Aiolfi A, Riva CG, Asti E, Ferrari D, Leppäniemi A, Ten Broek RPG, Brichon PY, Kluger Y, Fraga GP, Frey G, Andreollo NA, Coccolini F, Frattini C, Moore EE, Chiara O, Di Saverio S, Sartelli M, Weber D, Ansaloni L, Biffi W, Corte H, Wani I, Baiocchi G, Cattani P, Catena F, Bonavina L (2019) Esophageal emergencies: WSES guidelines. *World J Emerg Surg* 14:26. <https://doi.org/10.1186/s13017-019-0245-2>
- AUGIS, Maynard N, Beckingham I (2016) The Provision of Services for Upper Gastrointestinal Surgery. <https://www.augis.org/Portals/0/Guidelines/Provision-of-Services-June-2016.pdf>
- Varaganam M, Hardwick R, Riley S, Chadwick G, Cromwell DA, Groene O (2018) Changes in volume, clinical practice and outcome after reorganisation of oesophago-gastric cancer care in England: A longitudinal observational study. *Eur J Surg Oncol* 44:524–531. <https://doi.org/10.1016/j.ejso.2018.01.001>
- Schmidt SC, Strauch S, Rösch T, Veltzke-Schlieker W, Jonas S, Pratschke J, Weidemann H, Neuhaus P, Schumacher G (2010) Management of esophageal perforations. *Surg Endosc* 24:2809–2813. <https://doi.org/10.1007/s00464-010-1054-6>
- Tuebergen D, Rijcken E, Mennigen R, Hopkins AM, Senninger N, Bruwer M (2008) Treatment of thoracic esophageal anastomotic leaks and esophageal perforations with endoluminal stents: efficacy and current limitations. *J Gastrointest Surg Off J Soc Surg Aliment Tract* 12:1168–1176. <https://doi.org/10.1007/s11605-008-0500-4>
- van Boeckel PGA, Sijbring A, Vleggaar FP, Siersema PD (2011) Systematic review: temporary stent placement for benign rupture or anastomotic leak of the oesophagus. *Aliment Pharmacol Ther* 33:1292–1301. <https://doi.org/10.1111/j.1365-2036.2011.04663.x>
- Salminen P, Gullichsen R, Laine S (2009) Use of self-expandable metal stents for the treatment of esophageal perforations and anastomotic leaks. *Surg Endosc* 23:1526–1530. <https://doi.org/10.1007/s00464-009-0432-4>
- R Core Team (2021) R: A language and environment for statistical computing. R Foundation for Statistical Computing, Vienna, Austria. <https://www.R-project.org/>
- Therneau T (2021) A Package for Survival Analysis in R. R package version 3.4-0. <https://CRAN.R-project.org/package=survival>
- Wickham H (2016) ggplot2: Elegant Graphics for Data Analysis. Springer-Verlag, New York
- Brinster CJ, Singhal S, Lee L, Marshall MB, Kaiser LR, Kucharczuk JC (2004) Evolving options in the management of esophageal

- perforation. *Ann Thorac Surg* 77:1475–1483. <https://doi.org/10.1016/j.athoracsur.2003.08.037>
17. Bhatia NL, Collins JM, Nguyen CC, Jaroszewski DE, Vikram HR, Charles JC (2008) Esophageal perforation as a complication of esophagogastroduodenoscopy. *J Hosp Med* 3:256–262. <https://doi.org/10.1002/jhm.289>
 18. Griffiths EA, Yap N, Poulter J, Hendrickse MT, Khurshid M (2009) Thirty-four cases of esophageal perforation: the experience of a district general hospital in the UK. *Dis esophagus Off J Int Soc Dis Esophagus* 22:616–625. <https://doi.org/10.1111/j.1442-2050.2009.00959.x>
 19. Sung SW, Park J-J, Kim YT, Kim JH (2002) Surgery in thoracic esophageal perforation: primary repair is feasible. *Dis esophagus Off J Int Soc Dis Esophagus* 15:204–209. <https://doi.org/10.1046/j.1442-2050.2002.00251.x>
 20. Vallböhmer D, Hölscher AH, Hölscher M, Bludau M, Gutschow C, Stippel D, Bollschweiler E, Schröder W (2010) Options in the management of esophageal perforation: analysis over a 12-year period. *Dis esophagus Off J Int Soc Dis Esophagus* 23:185–190. <https://doi.org/10.1111/j.1442-2050.2009.01017.x>
 21. Richardson JD (2005) Management of esophageal perforations: the value of aggressive surgical treatment. *Am J Surg* 190:161–165. <https://doi.org/10.1016/j.amjsurg.2005.05.004>
 22. Kotsis L, Kostic S, Zubovits K (1997) Multimodality treatment of esophageal disruptions. *Chest* 112:1304–1309. <https://doi.org/10.1378/chest.112.5.1304>
 23. Suarez-Poveda T, Morales-Urbe CH, Sanabria A, Llano-Sánchez A, Valencia-Delgado AM, Rivera-Velázquez LF, Bedoya-Ospina JF (2014) Diagnostic performance of CT esophagography in patients with suspected esophageal rupture. *Emerg Radiol* 21:505–510. <https://doi.org/10.1007/s10140-014-1222-4>
 24. Vogel SB, Rout WR, Martin TD, Abbitt PL (2005) Esophageal perforation in adults: aggressive, conservative treatment lowers morbidity and mortality. *Ann Surg* 241:1013–1016. <https://doi.org/10.1097/01.sla.0000164183.91898.74>
 25. Griffin SM, Lamb PJ, Shenfine J, Richardson DL, Karat D, Hayes N (2008) Spontaneous rupture of the oesophagus. *Br J Surg* 95:1115–1120. <https://doi.org/10.1002/bjs.6294>
 26. Hasan S, Jilaihawi ANA, Prakash D (2005) Conservative management of iatrogenic oesophageal perforations—a viable option. *Eur J cardio-thoracic Surg Off J Eur Assoc Cardio-thoracic Surg* 28:7–10. <https://doi.org/10.1016/j.ejcts.2005.03.006>
 27. Moghissi K, Pender D (1988) Instrumental perforations of the oesophagus and their management. *Thorax* 43:642–646. <https://doi.org/10.1136/thx.43.8.642>
 28. Salo J, Sihvo E, Kauppi J, Räsänen J (2013) Boerhaave's syndrome: lessons learned from 83 cases over three decades. *Scand J Surg SJS Off organ Finnish Surg Soc Scand Surg Soc* 102:271–273. <https://doi.org/10.1177/1457496913495338>
 29. Schweigert M, Beattie R, Solymosi N, Booth K, Dubecz A, Muir A, Moskorz K, Stadlhuber RJ, Ofner D, McGuigan J, Stein HJ (2013) Endoscopic stent insertion versus primary operative management for spontaneous rupture of the esophagus (Boerhaave syndrome): an international study comparing the outcome. *Am Surg* 79:634–640. <https://doi.org/10.1177/000313481307900627>
 30. The Society for Cardiothoracic Surgery in Great Britain & Ireland (2008) Third National Thoracic Surgery Activity & Outcomes Report. <https://www.e-dendrite.com/Publishing/Reports/Cardiothoracic-Surgery/Thoracic2018.pdf>
 31. The Royal College of Surgeons of England, The Association of Upper GI Surgeons (AUGIS), The British Society of Gastroenterology (BSG), Royal College of Radiologists (RCR), (HSCIC) H and SCIC (2013) National Oesophago-gastric Cancer Audit - 2013, Annual report

Publisher's Note Springer Nature remains neutral with regard to jurisdictional claims in published maps and institutional affiliations.

Authors and Affiliations

Vasileios Charalampakis^{1,6} · Victor Roth Cardoso^{2,3} · Alistair Sharples⁷ · Maha Khalid¹ · Luke Dickerson⁸ · Tom Wiggins¹ · Georgios V. Gkoutos^{2,3,4,5} · Olga Tucker¹ · Paul Super¹ · Martin Richardson¹ · Rajwinder Nijjar¹ · Rishi Singhal^{1,9} 

¹ Upper GI Unit, University Hospital Birmingham NHS Foundation Trust, Birmingham, UK

² Institute of Cancer and Genomic Sciences, University of Birmingham, Birmingham, UK

³ Health Data Research UK Midlands, Birmingham, UK

⁴ NIHR Biomedical Research Centre, Birmingham B15 2TT, UK

⁵ NIHR Surgical Reconstruction and Microbiology Research Centre, Birmingham B15 2TT, UK

⁶ Athens Medical Center, Athens, Greece

⁷ Department of Upper GI and Bariatric Surgery, University Hospital of North Midlands, Stoke-on-Trent, UK

⁸ Liverpool University Hospitals NHS Foundation Trust, Liverpool, UK

⁹ Consultant Bariatric and Upper GI Surgeon, Birmingham Heartlands Hospital, University Hospital Birmingham NHS Foundation Trust, Birmingham, UK