

Reconstruction of Sphenoid Wing Dysplasia in Neurofibromatosis Type-1 Patients

Goddard, Mr Naveen Virin; Dunne, Mr Jonathan; Ghorbanian, Mr Samim; Eccles, Mr Simon

DOI:

[10.1016/j.jpra.2021.10.002](https://doi.org/10.1016/j.jpra.2021.10.002)

License:

Creative Commons: Attribution (CC BY)

Document Version

Publisher's PDF, also known as Version of record

Citation for published version (Harvard):

Goddard, MNV, Dunne, MJ, Ghorbanian, MS & Eccles, MS 2022, 'Reconstruction of Sphenoid Wing Dysplasia in Neurofibromatosis Type-1 Patients: An Evolving Technique', *JPRAS Open*, vol. 31, pp. 67-71.
<https://doi.org/10.1016/j.jpra.2021.10.002>

[Link to publication on Research at Birmingham portal](#)

General rights

Unless a licence is specified above, all rights (including copyright and moral rights) in this document are retained by the authors and/or the copyright holders. The express permission of the copyright holder must be obtained for any use of this material other than for purposes permitted by law.

- Users may freely distribute the URL that is used to identify this publication.
- Users may download and/or print one copy of the publication from the University of Birmingham research portal for the purpose of private study or non-commercial research.
- User may use extracts from the document in line with the concept of 'fair dealing' under the Copyright, Designs and Patents Act 1988 (?)
- Users may not further distribute the material nor use it for the purposes of commercial gain.

Where a licence is displayed above, please note the terms and conditions of the licence govern your use of this document.

When citing, please reference the published version.

Take down policy

While the University of Birmingham exercises care and attention in making items available there are rare occasions when an item has been uploaded in error or has been deemed to be commercially or otherwise sensitive.

If you believe that this is the case for this document, please contact UBIRA@lists.bham.ac.uk providing details and we will remove access to the work immediately and investigate.

ELSEVIER

Contents lists available at ScienceDirect

JPRAS Open

journal homepage: www.elsevier.com/locate/jpra



Reconstruction of Sphenoid Wing Dysplasia in Neurofibromatosis Type-1 Patients: An Evolving Technique ☆☆☆

Mr Naveen Virin Goddard^{a,*}, Mr Jonathan Dunne^b,
Mr Samim Ghorbanian^b, Mr Simon Eccles^b

^a University of Birmingham, Birmingham, B15 2TT

^b Chelsea and Westminster Hospital, 369 Fulham Road, London, SW10 9NH

ARTICLE INFO

Article history:

Received 19 July 2021

Accepted 18 October 2021

Available online 10 November 2021

Keywords:

Neurofibromatosis type-1

sphenoid wing dysplasia

reconstruction

titanium implant

arachnoid cyst decompression

Introduction

Neurofibromatosis type-1 (NF-1) is a genetic disorder affecting 1 in 2500 to 1 in 3000 people worldwide.¹ NF-1 causes dysplasia of bone in addition to soft tissues, and sphenoid wing dysplasia is one such manifestation, occurring in 3–11% of patients.² It is characterised by changes in the orbital volume, and progressive proptosis secondary to herniation of the temporal lobe into the orbit;

☆ Name and address of department that work should be attributed: The Craniofacial Unit, Department of Plastic Surgery, Chelsea and Westminster Hospital, 369 Fulham Road, London, SW10 9NH, United Kingdom.

☆☆ This work was presented as a free poster at BAPRAS 2020 by the corresponding author on 10th December 2020.

* Corresponding Author. Mr Naveen Virin Goddard, University of Birmingham, Birmingham, B15 2TT. 07561056546.

E-mail address: nvgoddard2@hotmail.co.uk (M.N.V. Goddard).

<https://doi.org/10.1016/j.jpra.2021.10.002>

2352-5878/© 2021 The Author(s). Published by Elsevier Ltd on behalf of British Association of Plastic, Reconstructive and Aesthetic Surgeons. This is an open access article under the CC BY license (<http://creativecommons.org/licenses/by/4.0/>)

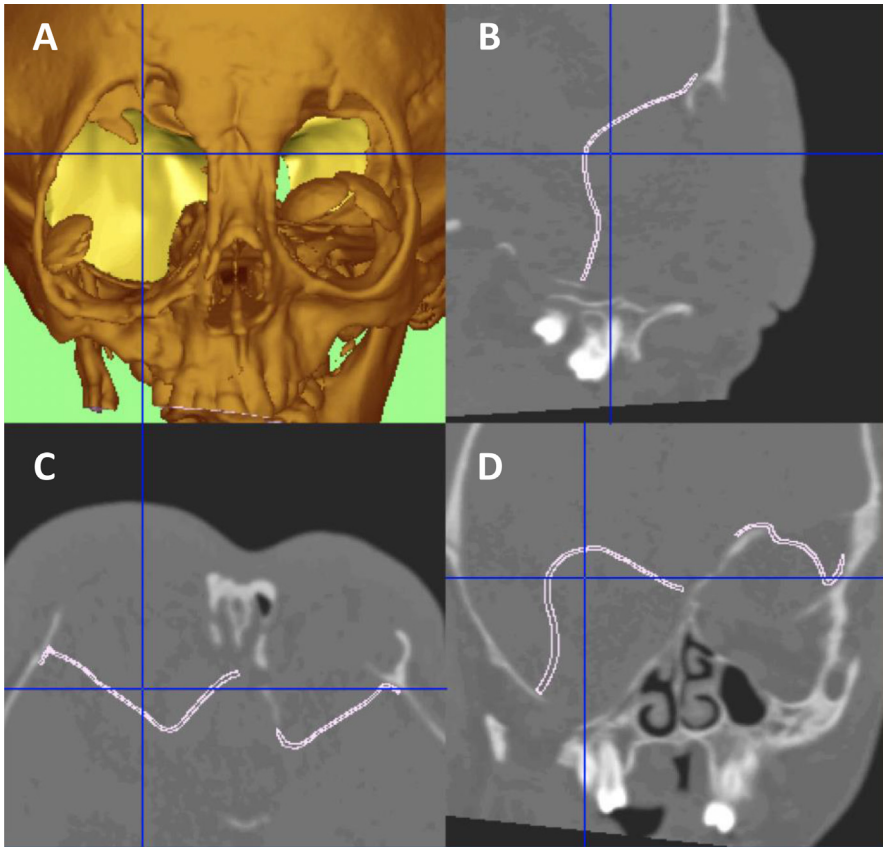

Figure 1. (A) 3D CT reconstruction of the sphenoid wing dysplasia defect. (B, C, D) CT planning of the custom-made titanium implants.

however, reports of surgical correction are sparse. Sequelae are devastating, with abnormal ocular movements, optic nerve stretch, and ultimately loss of vision.

The aim of this study was to report the evolution of a novel reconstructive technique for sphenoid wing dysplasia in four patients with NF-1.

Materials and Methods

All patients with NF-1 presenting to a single national referral unit between 1st January 2015 and 31st December 2020 were included. Data were reviewed retrospectively, and four patients who underwent surgical correction of sphenoid wing dysplasia were identified. A database was established to record patient demographics, surgical technique, complications, and visual and aesthetic outcomes.

Surgical Technique

A full pre-operative assessment of the patient is undertaken. Fine cut head and face computed tomography (CT) scans with contrast are performed to delineate the defect (Figure 1 A–D), and a custom-made three-dimensional (3D) printed titanium implant is developed based on the contralateral sphenoid bone in unilateral disease. In bilateral disease, it is modelled to reconstruct the defect as a best fit.

The patient is positioned supine and craniofacial infiltration injected within maximal dose limits. A bicoronal incision is used to elevate the following: (1) an anteriorly based sub-Galeal flap to the junction of the superior orbital rim and orbital roof and (2) an anteriorly based pericranial flap. Temporo-parietal craniotomy is performed and the dura mater is incised. The associated arachnoid cyst of the temporal lobe is decompressed endoscopically to reduce the cerebral volume herniating through the dysplastic sphenoid wing, facilitating exposure of the defect. The titanium implant is secured to the margins of the defect with unicortical screws (Supplementary Figure 1 A, B), and the craniotomy bone flap is secured with titanium plates. A subcutaneous redivac drain is inserted, and the skin is closed with 4/0 Vicryl deep dermal sutures, with 4/0 Vicryl Rapide in children and staples in adults. A head bandage is applied for 48 h. The drain is removed at 48 h, or until drainage is less than 30 ml per 24 h.

Results

Four patients had sphenoid wing dysplasia requiring orbital reconstruction, with one patient having bilateral sphenoid wing reconstruction (Supplementary Figure 2). Two patients had no vision preoperatively, one had unchanged limited vision postoperatively, one had resolution of epiphora postoperatively and one had unchanged vision with subsequent surgery for a pre-existing left convergent squint.

The first two cases had craniotomy and reconstruction with a non-anatomical titanium mesh. Access was difficult in these cases, and defining the posterolateral border of the defect required two assistants, with a less anatomically precise reconstruction, differing to the non-pathological side. The final three cases, performed on two patients, had endoscopic decompression of the arachnoid cyst to improve exposure of the defect, and a custom-made titanium 3D printed implant. Access and implant placement was significantly improved, and reconstruction modelled on the contralateral side, or a computer-based reconstruction in the bilateral case. One patient had a cerebrospinal fluid (CSF) leak, successfully managed with a shunt. Pre- and postoperative clinical photographs of two patients are shown in Supplementary Figure 3 (Supplementary Figure 3 A–I) and Supplementary Figure 4 (Supplementary Figure 4 A–J).

Discussion

This series details our management of sphenoid wing dysplasia in patients with NF-1 and is one of the largest reported to date. Orbital reconstruction in sphenoid wing dysplasia is a sight-preserving procedure, reducing optic nerve stretch, correcting proptosis and buphthalmos, and improving appearance. Our evolution towards arachnoid cyst decompression has significantly improved access and reduced the volume of temporal lobe prolapse. In addition, our refined reconstructive approach has accurately restored orbital volume using custom-made titanium implants.

At present, there is still no accepted gold standard for the surgical management of the defects resulting from sphenoid wing dysplasia.

In our centre, all patients are managed by a multidisciplinary team, with every relevant medical, surgical and psychological subspecialties involved throughout. In our practice, surgical intervention is guided by visual symptoms, rate of expansion of orbital volume and degree of proptosis. Evidence of progressive visual impairment in conjunction with temporal lobe herniation due to sphenoid wing dysplasia mandates surgery (Supplementary Figure 5 A–D). This cohort of patients presented to us with sphenoid wing dysplasia and established herniation with visual deterioration, and therefore surgery was required. Despite two patients having no vision preoperatively, surgery was still indicated to arrest the advancing herniation (Supplementary Figure 6 A–I). Where sphenoid wing dysplasia is in its early stages with the absence of visual deterioration, serial imaging is utilised to monitor for change.

The objectives of surgery are to restore the barrier between the orbit and the temporal lobe, thus allowing the preservation of vision and improvement of ocular movement. For many years, titanium mesh has been used to repair defects as it offered a solution to bone resorption and recurrence of symptoms associated with traditional split bone grafts.³ However, the use of titanium mesh has been

associated with the development of infection, adhesions and recurrence of dural herniation.⁴ Therefore, new techniques have been developed including the use of titanium mesh covered by lyophilised dura, which is reported to prevent the adherence of the mesh and the passage of meningoencephalocele through its permeations.⁵ In our series, we have not had any implant-related infections, and we believe that in the presence of healthy vascularised soft tissue cover, the risk is small.

Other alloplastic materials such as high-density porous polyethylene (HDPP)⁴ and synthetic bone cement (polymethyl methacrylate (PMMA))⁶ have been used as alternatives to titanium mesh. However, both materials have limitations in their ability to contour to the native sphenoid wing and precisely reconstruct the defect.

Use of custom-made 3D printed titanium implants precisely reconstructs the defect and eliminates the need for remodelling intraoperatively, while providing a thin and durable barrier between the cranium and orbit. Furthermore, improved access to the defect created through endoscopic decompression of arachnoid cysts, makes the placement and fixation of the implant simpler.

Restoring orbital volume is a key factor in re-establishing optimal function and cosmesis.⁷ Measurement of orbital volume would be useful to monitor the progression of sphenoid wing dysplasia and provide assessment of pre- and postoperative changes. However, there is still no accepted gold standard for measuring the orbital volume, and therefore, it has not been adopted into our practice.⁸

Targeted medical strategies have the potential to dramatically alter the treatment landscape in NF-1 by reducing the volume of disease prior to surgery or eliminating the need for surgery entirely. Recent results from trials initiated by the Neurofibromatosis Clinical Trials Consortium (NFCTC) have been extremely promising, demonstrating that Selumetinib (KOSELUGO, AstraZeneca, Cambridge, UK), a MEK inhibitor, can significantly reduce the size of NF1-associated plexiform neurofibromas.⁹ Indeed, in a recent phase II clinical trial, Selumetinib had a 72% response rate for volume reduction in inoperable plexiform neurofibromas.¹⁰

A future in which effective medical treatments for NF-1 tumours are available, alongside surgical interventions, may represent the future of management. However, as the advent of medical therapies to treat NF-1 is in its infancy, surgery remains the mainstay of managing this complex and debilitating condition. The orbital sequelae can be devastating, and our novel technique to reconstruct sphenoid wing dysplasia has durable results with a low complication rate.

Supplementary Figure 1. (A, B) 3D CT reconstructions showing the titanium implants *in situ*.

Declaration of Competing Interest

None declared

Acknowledgments

The authors would like to acknowledge Robin Richard and Cavendish Imaging for providing the clinical imaging used in this publication and the University of Birmingham for providing the Article Processing Charge (APC). None of the above parties played any role in the design, collection, analysis or writing of the publication.

Funding

The University of Birmingham kindly provided the Article Processing Charge.

Ethical Approval

Not required.

Consent

The authors have the full informed written consent of those who feature in the manuscript.

Supplementary materials

Supplementary material associated with this article can be found, in the online version, at doi:[10.1016/j.jptra.2021.10.002](https://doi.org/10.1016/j.jptra.2021.10.002).

References

1. Lammert M, Friedman JM, Kluwe L, et al. Prevalence of neurofibromatosis 1 in German children at elementary school enrollment. *Arch Dermatol*. 2005;141:71–74.
2. Arrington DK, Danehy AR, Peleggi A, et al. Calvarial defects and skeletal dysplasia in patients with neurofibromatosis type 1. *J Neurosurg Pediatr*. 2013;11:410–416.
3. Snyder BJ, Hanieh A, Trott JA, et al. Transcranial correction of orbital neurofibromatosis. *Plast Reconstr Surg*. 1998;102:633–642.
4. Niddam J, Bosc R, Suffee TM, et al. Treatment of sphenoid dysplasia with a titanium-reinforced porous polyethylene implant in orbitofrontal neurofibroma: report of three cases. *J Cranio-Maxillofacial Surg*. 2014;42:1937–1941.
5. Di Rocc C, Samii A, Tamburrini G, et al. Sphenoid dysplasia in neurofibromatosis type 1: a new technique for repair. *Childs Nerv Syst*. 2017;33:983–986.
6. Prathibha S, Parasar V, Yasmin S, et al. A multidisciplinary approach to sphenoid wing dysplasia presenting with pulsatile proptosis in neurofibromatosis Type 1: A rare case report. *Indian J Ophthalmol*. 2018;66:157–160.
7. Dubois L, Steenen SA, Gooris PJ, et al. Controversies in orbital reconstruction—I. Defect-driven orbital reconstruction: a systematic review. *Int J Oral Maxillofac Surg*. 2015;44:308–315.
8. Sentucq C, Schlund M, Bouet B, et al. Overview of tools for the measurement of the orbital volume and their applications to orbital surgery. *J Plast Reconstr Aesthet Surg*. 2020;74:581–591.
9. Dombi E, Baldwin A, Marcus LJ, et al. Activity of selumetinib in neurofibromatosis type 1-related plexiform neurofibromas. *N Engl J Med*. 2016;375:2550–2560.
10. Gross AM, Wolters P, Baldwin A, et al. SPRINT: Phase II study of the MEK 1/2 inhibitor selumetinib (AZD6244, ARRY-142886) in children with neurofibromatosis type 1 (NF1) and inoperable plexiform neurofibromas (PN). *J Clin Oncol*. 2018;36:10503.