

Altered hippocampal functional connectivity patterns in patients with cognitive impairments following ischaemic stroke

Jung, Jeyoung; Laverick, Rosanna; Nader, Kurdow; Brown, Thomas; Morris, Haley; Wilson, Martin; Auer, Dorothee P.; Rotshtein, Pia; Hosseini, Akram A.

DOI:

[10.1016/j.nicl.2021.102742](https://doi.org/10.1016/j.nicl.2021.102742)

License:

Creative Commons: Attribution-NonCommercial-NoDerivs (CC BY-NC-ND)

Document Version

Publisher's PDF, also known as Version of record

Citation for published version (Harvard):

Jung, J, Laverick, R, Nader, K, Brown, T, Morris, H, Wilson, M, Auer, DP, Rotshtein, P & Hosseini, AA 2021, 'Altered hippocampal functional connectivity patterns in patients with cognitive impairments following ischaemic stroke: a resting-state fMRI study', *NeuroImage: Clinical*, vol. 32, 102742. <https://doi.org/10.1016/j.nicl.2021.102742>

[Link to publication on Research at Birmingham portal](#)

General rights

Unless a licence is specified above, all rights (including copyright and moral rights) in this document are retained by the authors and/or the copyright holders. The express permission of the copyright holder must be obtained for any use of this material other than for purposes permitted by law.

- Users may freely distribute the URL that is used to identify this publication.
- Users may download and/or print one copy of the publication from the University of Birmingham research portal for the purpose of private study or non-commercial research.
- User may use extracts from the document in line with the concept of 'fair dealing' under the Copyright, Designs and Patents Act 1988 (?)
- Users may not further distribute the material nor use it for the purposes of commercial gain.

Where a licence is displayed above, please note the terms and conditions of the licence govern your use of this document.

When citing, please reference the published version.

Take down policy

While the University of Birmingham exercises care and attention in making items available there are rare occasions when an item has been uploaded in error or has been deemed to be commercially or otherwise sensitive.

If you believe that this is the case for this document, please contact UBIRA@lists.bham.ac.uk providing details and we will remove access to the work immediately and investigate.



Altered hippocampal functional connectivity patterns in patients with cognitive impairments following ischaemic stroke: A resting-state fMRI study

JeYoung Jung^a, Rosanna Laverick^b, Kurdow Nader^c, Thomas Brown^e, Haley Morris^e, Martin Wilson^b, Dorothee P. Auer^{d,e}, Pia Rotshtein^{b,*}, Akram A. Hosseini^{b,e,f,*}

^a School of Psychology, University of Nottingham, UK

^b School of Psychology, University of Birmingham, UK

^c University Hospital Birmingham NHS Trust, Birmingham, UK

^d NIHR Nottingham BRC, University of Nottingham, UK

^e Division of Clinical Neuroscience, University of Nottingham, UK

^f Department of Neurology, Nottingham University Hospitals NHS Trust, Queen's Medical Centre, Nottingham, UK

ARTICLE INFO

Keywords:

Ischemic stroke
Cognitive impairment
Hippocampus
Resting-state functional magnetic resonance imaging
Functional connectivity

ABSTRACT

Background: Ischemic stroke with cognitive impairment is a considerable risk factor for developing dementia. Identifying imaging markers of cognitive impairment following ischemic stroke will help to develop prevention strategies against post-stroke dementia.

Methods: We investigated the hippocampal functional connectivity (FC) pattern following ischemic stroke, using resting-state fMRI (rs-fMRI). Thirty-three cognitively impaired patients after ischemic stroke and sixteen age-matched controls with no known history of neurological disorder were recruited for the study. No patient had a direct ischaemic insult to hippocampus on the examination of brain imaging. Seven subfields of hippocampus were used as seeds region for FC analyses.

Results: Across all hippocampal subfields, FC with the inferior parietal lobule was reduced in stroke patients as compared with healthy controls. This decreased FC included both supramarginal gyrus and angular gyrus. The FC of hippocampal subfields with cerebellum was increased. Importantly, the degree of the altered FC between hippocampal subfields and inferior parietal lobule was associated with their impaired memory function.

Conclusion: Our results demonstrated that decreased hippocampal-inferior parietal lobule connectivity was associated with cognitive impairment in patients with ischemic stroke. These findings provide novel insights into the role of hippocampus in cognitive impairment following ischemic stroke.

1. Introduction

Stroke is a worldwide leading cause of death and disability and ischemic stroke accounts for around 71% of all strokes (Gorelick et al., 2011). Despite intensive treatment, and rehabilitation, more than half of the patients with ischemic stroke cannot return to work due to the remaining physical or cognitive dysfunction (Campbell et al., 2019). Cognitive impairment after a stroke is common and leads to post-stroke dementia (Al-Qazzaz et al., 2014). In particular, stroke patients with cognitive impairment have an increased risk of developing vascular or other types of dementia at 5 years (Wentzel et al., 2001). Patients with ischemic stroke are at increased risk of developing vascular cognitive

impairment ranging from mild cognitive impairment (MCI) to vascular dementia (Rockwood et al., 1999). Despite this significant link between ischemic stroke with vascular cognitive impairment (Rockwood et al., 2000), its underlying neural mechanism remains unclear. It is important to identify markers for developing cognitive impairment following ischemic stroke, which might be beneficial to prevent from progression to vascular dementia.

Vascular dementia is characterised by cognitive impairment due to vascular lesions, post-stroke territorial or lacunar infarctions, and/or cerebral microbleeds. Although the highest impact of stroke at the time of diagnosis is on the attention and executive functions, memory impairment is prevalent ranging from 23% to 55% at 3 months and it

* Corresponding authors at: Department of Neurology, Nottingham University Hospitals NHS Trust, Queen's Medical Centre, Nottingham, UK.

E-mail addresses: p.rotshtein@bham.ac.uk (P. Rotshtein), ahosseini@doctors.org.uk (A.A. Hosseini).

<https://doi.org/10.1016/j.nicl.2021.102742>

Received 24 October 2020; Received in revised form 6 June 2021; Accepted 21 June 2021

Available online 26 June 2021

2213-1582/© 2021 Published by Elsevier Inc. This is an open access article under the CC BY-NC-ND license (<http://creativecommons.org/licenses/by-nc-nd/4.0/>).

remains up to 31% one year after the stroke onset (Snaphaan and de Leeuw, 2007). The human memory system is a complex structure, with different functionalities (long-term and short-term memory), supported by various brain areas including medial temporal lobe (e.g., hippocampus), inferior and lateral temporal lobe, basal ganglia, cerebellum, and prefrontal cortex (Thompson and Kim, 1996). Based on stroke location and severity, memory functions can be involved and results in memory decline (Al-Qazzaz et al., 2014). As hippocampus play a crucial role in encoding and consolidation of both short-term and long-term memory as well as spatial processing (Bird and Burgess, 2008), here, we focus on hippocampus in patients with cognitive impairment following ischemic strokes.

Changes to the structure and function of the hippocampus (e.g., atrophy or decreased activation) is considered predictive of progression from MCI to Alzheimer's disease (AD) (Barnes et al., 2009). These hippocampal alterations have been associated with cognitive decline or post-stroke dementia (Blum et al., 2012; Gemmell et al., 2012; Yang et al., 2014). Werden et al (2017) reports hippocampal volume loss 6 weeks after ischemic strokes as compared to healthy controls. Hippocampus is composed of cytoarchitecturally different subfields such as cornu ammonis (CA1-CA3), subiculum, and dentate gyrus (DG) (Amunts et al., 2005) and each subfield plays a specific role within the hippocampal circuitry (Berron et al., 2016; Hodgetts et al., 2017; Neunuebel and Knierim, 2014). Especially, in the early stage of AD, neuron loss are more prominent in the CA1 and subiculum (Rossler et al., 2002). The CA3 and DG is associated with auditory immediate recall, while CA1 is related to auditory delayed recall in temporal lobe epilepsy patients with hippocampal sclerosis (Mueller et al., 2012). However, the subfields of hippocampal functional changes after an ischemic stroke and their association with cognitive impairment remain less clear.

Resting-state functional magnetic resonance imaging (rsfMRI) measures the temporal correlation of spontaneous low-fluctuations (typically < 0.1 Hz) in the blood oxygenation level-dependent (BOLD) signals among different brain areas, providing a measure of temporal coherence between brain regions at rest – functional connectivity (FC). Studies of rsfMRI have provided important insights in healthy brain systems and in various disorders (Lee et al., 2013; Zhang and Raichle, 2010). FC changes (increased or decreased relative to normal) in prefrontal, temporal, and premotor regions as well as in default mode network (DMN) have been reported in schizophrenia (Garrity et al., 2007; Zhou et al., 2007) and disruptions within the DMN have been observed in Alzheimer's disease (Zhang et al., 2010), major depression (Greicius et al., 2007), and schizophrenia. Further, rsfMRI has been used to aid the diagnosis and assessment of Alzheimer disease (Chen et al., 2011; Zhou et al., 2010) and consciousness level (Vanhaudenhuyse et al., 2010).

Recent rsfMRI studies of stroke patients have demonstrated disruptions in the FC in the lesioned and *peri*-lesioned parenchyma, followed by connectivity-based reorganization, and subsequent functional recovery (Baldassarre et al., 2016; Kroll et al., 2017; Ovadia-Caro et al., 2014). The interhemispheric FC is reduced after acute ischemia, which correlates with patients' impaired cognitive performance (Carter et al., 2010; Puig et al., 2018). Specifically, the motor network FC is decreased in patients with ischemic stroke (Golestani et al., 2013) and the FC improves alongside with motor function recovery (Wang et al., 2010; Zheng et al., 2016). The FC analyses of DMN after ischemic stroke in patients with cognitive impairment has shown a decreased FC of the precuneus with multiple brain regions such as frontal, temporal and subcortical areas; as well as an increased FC with the middle/inferior temporal gyrus (Sun et al., 2011). Another study has examined the hippocampal FC and its changes related to cognitive therapy (computer-assisted cognitive rehabilitation) within 6 months after ischemic stroke (Yang et al., 2014). The patients in their study had abnormal hippocampal FC with insula, cerebellum, prefrontal and temporal cortex, compared with controls. After cognitive therapy, the hippocampal FC with prefrontal cortex and precuneus increased in the patient group, and was associated with improved memory function. A study of patients

with transient ischemic attack revealed decreased amplitude of low frequency fluctuation – spontaneous brain activity - in middle temporal gyrus, compared to controls (Lv et al., 2019). These studies have shown that even in those with transient ischemic attacks, the event induces FC alterations in various brain regions. However, there is little known about the impact of FC following an ischemic stroke.

RsfMRI can be useful for clinical investigation when it is included in an existing acute stroke imaging protocol. Necessary rsfMRI scans can be acquired in a relatively short period of time (usually < 10 mins) with minimal demands on the patient, which makes it as an optimal option for clinical settings. After the acute phase, plasticity-related recovery occurs and improvement can be determined by functional reorganization of brain networks via FC changes (Grefkes and Fink, 2011). Accumulating evidence demonstrates the usefulness of connectivity based approach using rsfMRI to study stroke and its recovery (Grefkes and Fink, 2014; Ovadia-Caro et al., 2014). Accordingly, novel therapeutic approaches employing non-invasive brain stimulation after stroke target modulation of connectivity in neural networks (Grefkes and Fink, 2011; Sehm et al., 2012).

In the current study, we employed rs-fMRI to explore the pattern of hippocampal FC after an ischemic stroke in patients with post-stroke cognitive impairment. To provide detailed hippocampal FC, we used the cytoarchitectonic probabilistic maps of hippocampus, which divides it into 7 subfields (CA1, CA2, CA3, DG, EC, HATA, and Subiculum) (Amunts et al., 2005; Eickhoff et al., 2005). We hypothesized that there could be altered patterns of hippocampal FC in patients after ischemic stroke as compared with controls. The degree of changes in the hippocampal FC would be associated with their impaired memory function.

2. Materials and methods

2.1. Participants

We used data from the Hippocampal Pathology in Post-Stroke Cognitive Impairment study (HiPPS-CI) (a total of 71 stroke patients and 20 age-matched controls) acquired from two West-Midlands hospitals (Queen Elizabeth Birmingham and Sandwell General Hospital) between July 2015 and January 2019.

Thirty-three patients (6 females, mean age 62.5 ± 13.4 years) were included in this study. Our inclusion criteria for the study were (a) recent (less than three months) clinically diagnosed ischemic stroke, (b) age >18 to <90 years, (c) able and willing to provide informed consent and (d) cognitive impairment (Montreal cognitive assessment MoCA $\leq 26/30$). Stroke patients were excluded from the study if they (a) had contraindication to have MRI e.g. metal foreign body (pacemaker, aneurysm clip, possibility of metal fragments in the eye, etc), (b) unfit or unable to tolerate MRI, (c) severe disabling stroke (m-Rankin Scale > 4) (Fish, 2011), (d) known pre-stroke dementia or cognitive impairment as confirmed by family members or medical documents, (e) if their lesion directly affected the hippocampus region. Stroke patients were recruited within their hospital admission. At this stage, informed consent was taken, and clinical information was recorded. The participants were invited to take part in a cognitive assessment, and have MRI at 3 T within three months of stroke.

Sixteen age-matched controls with no previous history of neurological disorder (8 females, mean age = 61.2 ± 9.5 years) were consented during the same period. They were recruited as healthy relatives of stroke patients or from the local community.

The study obtained approval from the UK Health Research Authority and the Research Ethics Committee (15/WM/0209).

2.2. Clinical and cognitive evaluation

Clinical profiles were obtained from the clinical records of the patients. The control group provided self-report information of their health. For each participant, we assessed the National Institute of Health

Stroke Scale (NIHSS) on the day of admission and computed a vascular risk score based on the Framingham stroke risk profile (FSRP). FSRP is an estimate of the individual's stroke risk in the next 10 years, which represents a level of vascular health (Wolf et al., 1991). FSRP includes the following risk factors: age, systolic blood pressure (taken at admission to hospital), antihypertensive medication, diabetes, cigarette smoking, history of cardiovascular disease, and atrial fibrillation. A higher vascular risk score indicated worse prognosis for further stroke incidence, and lower overall vascular health. Cognition was assessed using Montreal Cognitive Assessment, MoCA (Nasreddine et al., 2005) and Birmingham Cognitive Screen, BCoS (Bickerton et al., 2015; Humphreys et al., 2012; Pan et al., 2015). The BCoS assessed the participants' cognitive profiles across cognitive domains including (a) attention and executive function, (b) language, (c) memory, (d) number, and (e) praxis from 22 tasks. Some participants could not complete the sub-questions of each task. A test of verbal fluency (Lezak, 1976) was also included in the cognitive battery, as it is widely used in assessment of neurological patients (Henry and Crawford, 2004; Herbert et al., 2014).

In addition, each participant's functional independence was assessed by using the Barthel index (Mahoney and Barthel, 1965). The hospital anxiety and depression scale (HADS) (Zigmond and Snaith, 1983) was utilised to assess the participants' mood. The MoCA, Barthel and HADS assessments were performed during their hospital admission as part of clinical care or by the Clinical Research Nurses.

2.3. Statistical analysis

Differences in demographics and clinical scales between the stroke patients and controls were analysed using a *t*-test for continuous variables (age, years of education, FSRP, MoCA, Barthel, HADS, and verbal fluency) and χ^2 test for gender.

The BCoS scores were analysed employing analysis of covariance (ANCOVA) with covariates including the age, gender, and years of education.

All statistical analyses were performed using IBM SPSS Statistics for Windows, version 24.0 (IBM Corporation, Armonk, NY, USA).

2.4. Image acquisition

A 3 T Philips Achieva scanner at the Birmingham University Imaging centre was used to acquire imaging data. During the rsfMRI, participants were asked to keep their eyes closed, lie as still as possible and to stay awake (6mins, the total volume: 180). Anatomical images were acquired the MP-RAGE sequence (TR = 8.4 ms, TE = 3.8 ms, matrix = 288×288 , resolution = $1 \times 1 \times 1 \text{ mm}^3$) covering the whole head. rsfMRI were obtained using a single-shot echo planer imaging (EPI) sequence (TR = 2000 ms, TE = 35 ms, matrix = 80×80 , number of slices = 32, resolution = $3 \times 3 \times 3 \text{ mm}^3$). The scanning protocol included additional image sequences (e.g. T2, FLAIR, MRS, DTI) which will be reported elsewhere. The rsfMRI was the 7th sequence and was collected at about 30 min into the scanning.

2.5. Lesion analysis

Patients' structural images were first wrapped into the MNI space, using the adjusted unified segmentation algorithm (Seghier et al., 2008). Identification and quantification of the ischemic lesions was performed manually by two raters (TB, HM) using MRICroGL (<https://www.nitrc.org/projects/mricrogl>). The final lesion constituted the overlapping area across the two raters. The accuracy of the lesion demarcation was confirmed and verified by a Neuroradiologist (KN). Lesion volume reported number of voxels ($1 \times 1 \times 1 \text{ mm}^3$). The results are summarised in Table 1. Two patients had a very small lesion, <1 voxel size, which was assessed as 0 in the lesion volume. The overlap maps were created in SPM and presented using MRICroGL (Fig. 1). The location of lesions were widely spread in this sample, with limited lesion overlaps

Table 1

Lesion location and size.

ID	Lesion Side	Lesion Location	Lesion Volume (voxel)
IS001	Left	Frontal lobe	558
IS002	Left	Basal ganglia	1
IS004	Left	Frontal + occipital lobe	6210
IS005	Left	Basal ganglia	37
IS006	Right	Frontal + parietal lobe	49
IS007	Right	Basal ganglia	276
IS008	Bilateral	Frontal lobe	296
IS010	Bilateral	Basal ganglia	18
IS011	Right	Temporal + parietal lobe	4
IS012	Right	Basal ganglia	5
IS013	Right	Basal ganglia	35
IS014	Left	Pons	40
IS016	Left	Cerebellum	42
IS017	Right	Temporal + parietal lobe	724
IS018	Left	Pons	68
IS019	Left	Frontal + temporal + parietal lobe	4808
IS020	Right	Pons	15
IS021	Left	Thalamus	3
IS022	Left	Basal ganglia (putamen)	8
IS023	Right	Basal ganglia	323
IS024	Left	Midbrain	5
IS026	Right	Thalamus	430
IS027	Bilateral	Cerebellum	35
IS028	Bilateral	Frontal lobe	71
IS029	Right	Temporal lobe	75
IS030	Left	Temporal lobe	219
IS031	Bilateral	Frontal lobe	191

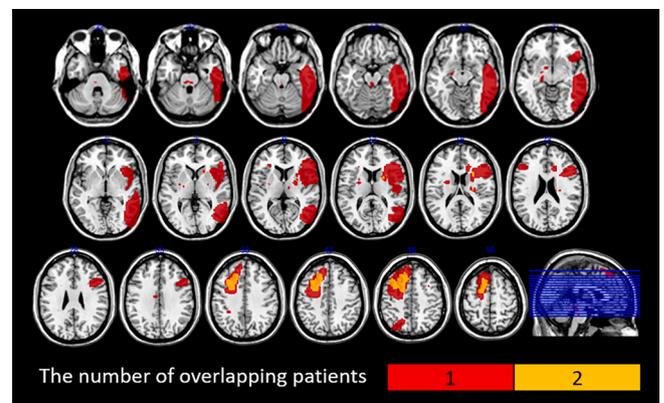

Fig. 1. The overlapping lesion maps.

across patients. No patient had a direct ischaemic insult to hippocampus.

2.6. Image pre-processing

Image pre-processing was performed using statistical parametric mapping (SPM 12) software (Wellcome Trust Centre for Neuroimaging) and the Data Processing Assistant for Resting State fMRI (DPARSF Advanced Edition, version 2.3) toolbox (Yan et al., 2016).

SPM 12 was used for slice timing correction, realignment, and coregistration to the individual's structural image. Participants with >2 mm translation or 1 degree of rotation were excluded from the analysis. To reduce the effect of head movements, we used four methods: censoring, global signal regression, 24-motion parameter regression, and scrubbing of high motion time points. Within the DPARSF, nuisance covariates were regressed out and the images were normalized using DARTEL (Ashburner, 2007) and smoothed with and 5 mm full-width half maximum Gaussian kernel. The results were filtered at 0.01–0.08 Hz (Satterthwaite et al., 2013). Nuisance covariates included 24 motion

parameters calculated from the six original motion parameters using Volterra expansion (Friston et al., 1996). Time points with a z-score >2.5 from the mean global power or >1 mm translation were identified as outliers using the ARTifact detection Tools software package (ART; www.nitrc.org/projects/artifact_detect). Each of these was entered as a covariate. White matter, cerebrospinal fluid, global tissue signal, and lesion volume were covaried out and linear detrending was performed to reduce motion-related artefacts (Anderson et al., 2011; Power et al., 2014; Weissenbacher et al., 2009). Four participants (3 patients and 1 control) were excluded due to having motion >2 mm of translation, 1° of rotation, or <6 min of data remaining after scrubbing high motion time points.

2.7. Functional connectivity analysis

Seed-based functional connectivity analyses were performed using the DPARSF. For the sub-fields of hippocampus, we used the template from the Anatomy toolbox's cytoarchitectonic probabilistic maps (Fig. 2) (Amunts et al., 2005; Eickhoff et al., 2005). The sub-fields of bilateral hippocampus were included in this analysis as a seed region (CA1, CA2, CA3, DG, EC, HATA, and Subiculum). To generate functional connectivity (FC) maps, bivariate correlations were calculated between each seed and the whole brain voxels. The correlation coefficient map was converted into z map by Fisher's r-to-z transform to improve the normality (Rosner, 2006). The resultant FC maps were generated for the stroke patients and the control groups using one-sample t-test and compared between the groups using t-tests in the SPM 12, accounting for lesion volume, age, gender, and the years of education. The statistical threshold was set at $p_{\text{FDR-corrected}} < 0.05$, $K_s > 50$ at a cluster level and $p < 0.001$ at a voxel level. In addition, we conducted a conjunction analysis across the sub-regions of hippocampus between the groups. The statistical threshold was set at $p_{\text{FDR-corrected}} < 0.05$, $K_s > 50$ at a cluster level and $p_{\text{FWE-corrected}} < 0.05$ at a voxel level.

In order to explore the relationship between the altered FC and patients' impaired cognitive functions, the Functional Connectivity (CONN) Toolbox (<http://web.mit.edu/swg/software.htm>) was used. Regions of interest (ROIs) were defined based on the seed-based functional connectivity results (conjunction analysis results, see Fig. 3). Five ROIs were used from the automated anatomical labelling (AAL) template (Rolls et al., 2020) including supramarginal gyrus (anterior and posterior), angular gyrus, superior parietal lobe, and cerebellum (Fig. 4). Pre-processed images were entered to the toolbox with the covariates (age, gender, and the years of education). The sub-regions of hippocampus were also included as ROIs. ROI-to-ROI analysis was performed between the hippocampal sub-regions and ROIs by calculating the bivariate correlation between each pair of ROIs. Then, correlation analysis was conducted to link the FC changes between ROIs and individual's impaired memory function, accounting for age, gender, and the years of education ($p_{\text{FDR-corrected}} < 0.05$).

3. Results

3.1. Demographics, clinical, and cognitive scores

Table 2 summarizes the results of demographics, clinical and cognitive scores. There was no age difference between the patients and control groups ($p > 0.7$). However, there was a significant difference in the years of education ($t = -2.40$, $p = 0.021$) and gender ($\chi^2 = 6.35$, $p = 0.017$) between the two groups.

The FSRP, Barthel, MoCA and HADS scores were significantly different between two groups (FSRP: $t = 2.90$, $p = 0.006$; Barthel: $t = -2.94$, $p = 0.007$; MoCA: $t = -2.73$, $p = 0.009$; HADS Anxiety: $t = 1.91$, $p = 0.065$; HADS Anxiety: $t = 5.84$, $p < 0.001$).

The BCos scores revealed that the stroke patients had impairments in their memory and language domains compared to the controls. In the memory domain, the stroke group scored lower in the immediate free recall ($F_{4, 29} = 8.14$, $p = 0.008$), delayed free recall ($F_{4, 28} = 5.08$, $p = 0.033$), and task recognition ($F_{4, 25} = 6.24$, $p = 0.019$) relative to the control group. In the language domain, the patients with stroke showed worse performance in picture naming ($F_{4, 29} = 4.54$, $p = 0.042$), sentence ($F_{4, 29} = 8.36$, $p = 0.007$) and non-word reading ($F_{4, 28} = 14.40$, $p < 0.001$) compared with the control group. The patients also scored lower in Complex Figure Copy compared to the controls ($F_{4, 26} = 5.95$, $p = 0.022$). There was no significant difference in the other domains ($F_s < 0.001$, $p_s > 0.97$).

3.2. Functional connectivity results

Seed-based functional connectivity analysis is displayed in the Fig. 3 and Table 3. The overall results revealed decreased hippocampal FC with the supramarginal gyrus (SMG) and angular gyrus (AG), and increased FC with the cerebellum in the stroke group compared to the control group. Additionally, the patients showed FC reduction between CA2-supplementary motor area and between DG-right inferior occipital gyrus.

In order to find the overlapping areas across the FC of the hippocampal subfields, a conjunction analysis was conducted. The results demonstrated that relative to the controls, FC between the hippocampus-SMG and hippocampus-AG decreased in the stroke group, while FC between the hippocampus and cerebellum increased.

3.3. The relationship between the altered FC and impaired cognitive functions in patients

We explored the relationship between the altered FC found in the stroke group and their cognitive scores (Fig. 4). The FC between the hippocampal sub-regions and ROIs (anterior SMG: aSMG, posterior SMG: pSMG, AG, and cerebellum) were extracted and correlated with the impaired memory function (immediate free recall, and delayed free recall, see Table 1), accounting for age, gender, and the years of education.

The analysis revealed that the delayed free recall score in the stroke

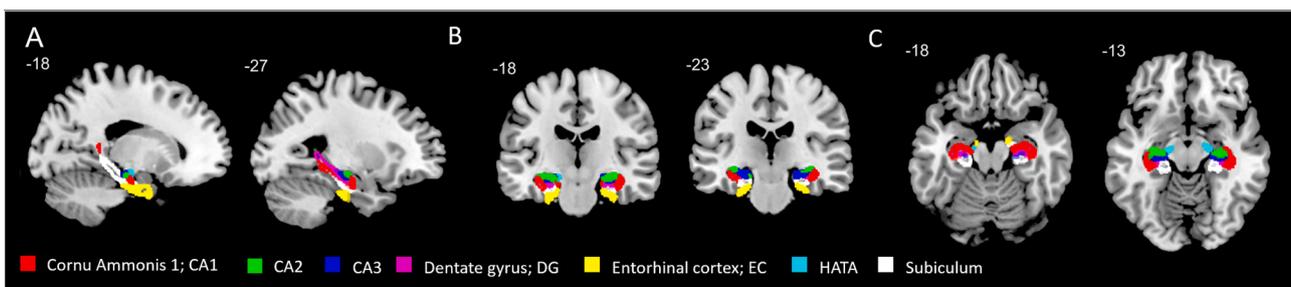

Fig. 2. The subfields of hippocampus.

Table 2
Demographic information, clinical and cognitive scores.

	HC (n = 16)	IS (n = 33)	Statistics	p value
Demographics: mean (SD)				
Gender, male/female	5/9	25/7	$\chi^2 = 6.35$	0.017*
Age	60.38 (9.33) (n = 13)	62.27 (13.02) (n = 33)	t = 0.48	0.637
Education, year	14.61 (3.09) (n = 13)	12.36 (2.67) (n = 28)	t = -2.40	0.021*
Clinical scales: mean (SD)				
FSRP	12.61 (12.26) (n = 13)	25.63 (14.13) (n = 32)	t = 2.90	0.006**
HADS Anxiety	2.50 (1.76) (n = 6)	6.14 (4.54) (n = 29)	t = 1.91	0.065
HADS Depression	1.00 (0.89) (n = 6)	5.45 (3.84) (n = 29)	t = 5.55	< 0.001***
Barthel	20.00 (0) (n = 6)	18.38 (2.97) (n = 29)	t = -2.94	0.007**
MoCA	26.57 (2.30) (n = 7)	21.36 (4.89) (n = 33)	t = -2.73	0.009**
NIHSS	N/A	5.78 (5.66) (n = 23)		
BCoS scores: mean (SD)			F	
Attention				
Apple cancellation	48.2 (1.8)	47.8 (3.6)	0.31	0.580
Left visual bilateral	8.0(0)	7.8 (0.6)	0.17	0.686
Right visual bilateral	8.0(0)	7.7 (1.5)	0.00	0.975
Left tactile bilateral	8.0(0)	7.8 (0.4)	1.06	0.314
Right tactile bilateral	8.0(0)	7.9 (1.8)	0.05	0.824
Rule finding and switching	11.7 (3.0)	10.4 (3.9)	0.28	0.600
Auditory attention accuracy	53.1 (1.3)	51.3 (4.9)	1.28	0.270
Memory				
Personal information	8 (0)	7.7 (1.5)	0.04	0.840
Time and space	5.9 (0.3)	5.7 (1.2)	0.30	0.590
Immediate free recall	9.2 (1.8)	6.6 (3.1)	8.14	0.008**
Immediate recognition	13.6 (1.8)	12.8 (1.5)	0.51	0.605
Delayed free recall	10.6 (1.6)	7.9 (3.3)	5.08	0.033*
Delayed recognition	13.5 (1.5)	12.5 (1.9)	0.77	0.388
Task recognition	9.9 (0.2)	9.4 (0.8)	6.24	0.019*
Figure copy	46.0 (2.1)	43.3 (3.0)	5.95	0.022*
Language				
Picture naming	13.5 (0.9)	11.8 (3.1)	4.54	0.042*
Sentence construction	7.9 (0.5)	7.4 (1.6)	0.42	0.520
Sentence reading (accuracy)	39.9 (7.2)	39.9 (7.0)	0.23	0.933
Sentence reading (second)	13.7 (3.6)	23.0 (11.7)	8.36	0.007**
Nonword reading (accuracy)	4.9 (2.1)	4.8 (1.5)	0.48	0.857
Nonword reading (second)	5.8 (1.1)	13.5 (8.3)	14.40	0.001***
Word writing	4.7 (0.8)	3.5 (1.4)	12.71	0.002**
Number				
Number reading	9 (0)	8.5 (0.7)	3.36	0.078
Number writing	4.9 (0.4)	4.8 (0.8)	0.05	0.820
Calculation	3.4 (1.1)	3.3 (0.9)	1.79	0.190
Praxis				
Multiple object use	11.9 (0.3)	11.8 (0.6)	0.77	0.440
Gesture prouction	11.8 (0.6)	11.2 (1.4)	1.40	0.150
Gesture recognition	5.8 (0.6)	5.7 (0.7)	0.28	0.770

IS: ischemic stroke patient, HC: healthy control, NIHSS: National Institute of Health Stroke Scale, FSRP: Framingham stroke risk profile, HADS: hospital anxiety and depression scale, MoCA: Montreal cognitive assessment, BCoS: Birmingham cognitive screen. N/A: not applicable. * p < 0.05, ** p < 0.01, *** p < 0.001

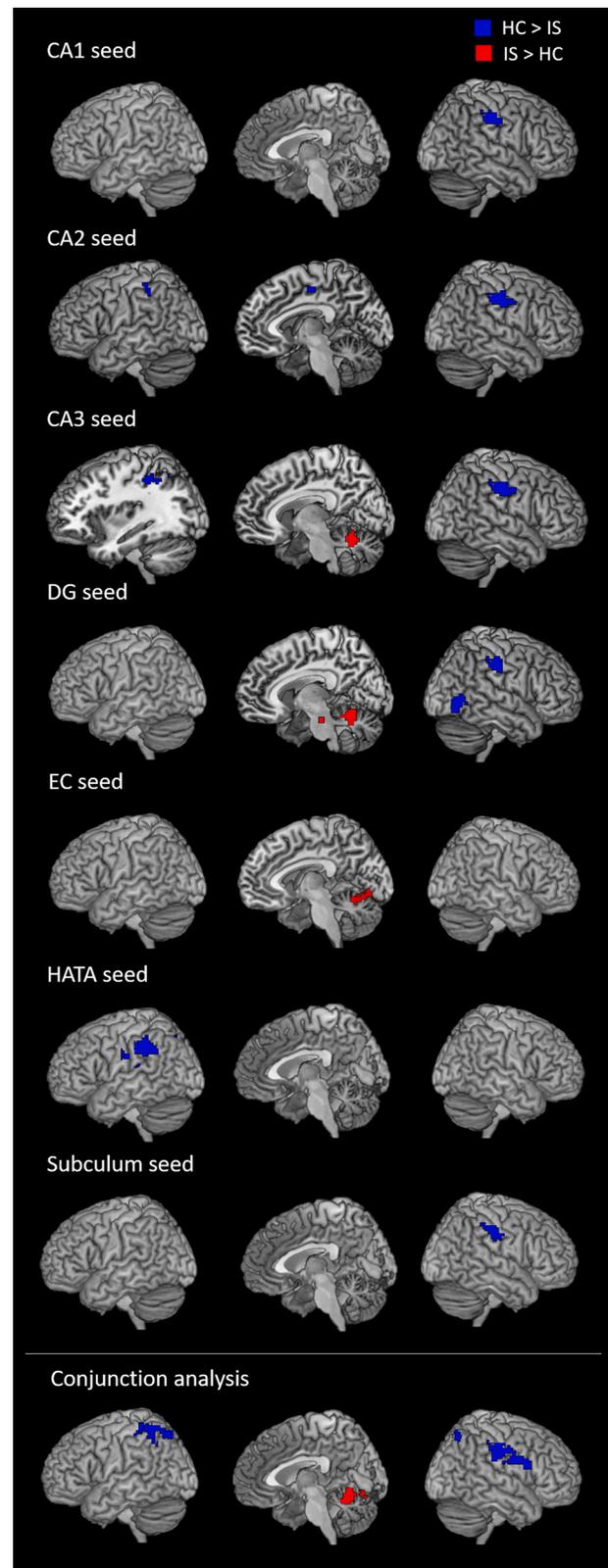

Fig. 3. The results of functional connectivity pattern of hippocampal subfields.

patients was negatively correlated with the CA1-left AG FC ($r = -0.51$, $p_{FDR-corrected} = 0.025$) and DG-left AG FC ($r = -0.45$, $p_{FDR-corrected} = 0.06$). The more decreased FC in the CA1-left AG and DG-left AG in the patients, the better score in the delayed free recall was observed. The stroke group showed a significant correlation between the EC-left aSMG

Table 3
The results of seed-based FC analysis.

	Contrast	Cluster region	Cluster extent	Peak MNI coordinate			Z score	
				x	y	z		
CA1	HC > IS	R SupraMarginal Gyrus	272	60	-27	39	4.61	
		R Postcentral Gyrus		60	-15	36	3.16	
	IS > HC	-						
CA2	HC > IS	R SupraMarginal Gyrus	676	54	-27	42	4.48	
		R Postcentral Gyrus		54	-18	42	4.44	
		R SupraMarginal Gyrus		42	-33	42	3.98	
		L Superior Parietal Lobule		416	-21	-57	48	3.88
		L Inferior Parietal Lobule			-39	-39	48	3.77
	L Inferior Parietal Lobule	-51	-30	39	3.73			
		IS > HC	-					
CA3	HC > IS	R SupraMarginal Gyrus	386	51	-30	39	4.89	
		R Postcentral Gyrus		57	-21	42	4.36	
		R Postcentral Gyrus		42	-30	42	4.35	
		L Postcentral Gyrus		442	-27	-39	45	4.09
		L Inferior Parietal Lobule			-45	-39	51	3.94
	L Inferior Parietal Lobule	-48	-30	36	3.94			
	IS > HC	Cerebellum	203	-6	-33	-15	4.2	
		Cerebellum		9	-54	-18	3.98	
		Cerebellum		3	-54	-24	3.95	
DG	HC > IS	R Inferior Temporal Gyrus	133	54	-66	-3	4.68	
		R Inferior Temporal Gyrus		48	-69	-12	4.06	
		R SupraMarginal Gyrus	563	60	-24	42	4.54	
		R SupraMarginal Gyrus		51	-33	42	4.3	
		L Posterior-Medial Frontal		0	-9	51	3.85	
		L Inferior Occipital Gyrus		128	-39	-72	-12	3.93
		L Inferior Temporal Gyrus	-45		-66	-6	3.62	
		L Inferior Temporal Gyrus	-42		-48	-15	3.45	
		L Precuneus	279	-15	-57	63	3.56	
		L Postcentral Gyrus		-51	-36	57	3.56	
	IS > HC	Cerebellum	500	3	-54	-15	4.56	
		Cerebellum		-6	-30	-15	4.39	
		Cerebellum		6	-15	-12	4.29	
EC	HC > IS	-						
	IS > HC	R Inferior Occipital Gyrus	91	30	-93	-3	3.99	
		R Inferior Occipital Gyrus		36	-87	-3	3.94	
		L Lingual Gyrus	197	-3	-75	-6	3.69	
		Cerebellum		9	-60	-15	3.59	
		Cerebellum		3	-69	-12	3.58	
HATA	HC > IS	L Inferior Parietal Lobule	500	-30	-57	39	4.63	
		L Inferior Parietal Sulcus		-48	-30	36	4.26	
		L SupraMarginal Gyrus		-60	-36	33	3.63	
		R SupraMarginal Gyrus		253	54	-18	27	3.9
		R SupraMarginal Gyrus			48	-30	39	3.78
	R SupraMarginal Gyrus	63	-21	30	3.56			
		IS > HC	-					
Subculum	HC > IS	R SupraMarginal Gyrus	131	57	-27	42	4.27	
		R Postcentral gyrus		57	-15	36	3.28	
	IS > HC	-						
Conjunction analysis	HC > IS	R SupraMarginal Gyrus	253	36	-36	36	Inf	
		R SupraMarginal Gyrus		45	-30	36	7.48	
		R Postcentral gyrus		60	-21	36	7.22	
		L Angular Gyrus	286	-33	-48	30	7.69	
		L Angular Gyrus		-33	-48	42	7.47	
		L Superior Parietal Lobule		-27	-72	51	7.09	
		R Angular Gyrus	72	27	-57	45	6.36	
		R Angular Gyrus		36	-69	54	6.18	
		R Angular Gyrus		33	-69	42	6.08	
		IS > HC	Cerebellum	129	-3	-57	-9	Inf
			Cerebellum		3	-54	-18	7.63
			Cerebellum		0	-72	-9	6.65

CA: Corne Ammonis; DG: Dentate Gyrus; EC: Entorhinal Cortex; IS: Ischemic stroke; HC: healthy control.

FC and immediate free recall score ($r = 0.42$, $p_{\text{FDR-corrected}} = 0.049$). The patients with stronger FC in the EC-left aSMG performed better in the immediate free recall. The control group showed no significant correlations (CA1-left AG & delayed free recall: $r = -0.49$, $p_{\text{FDR-corrected}} = 0.07$, DG-left AG & delayed free recall: $r = -0.46$, $p_{\text{FDR-corrected}} = 1$, EC-left aSMG & immediate free recall: $r = 0.36$, $p_{\text{FDR-corrected}} = 1$) (Fig. S1).

4. Discussion

The current study examined the altered FC of the hippocampal subfields in patients with post-stroke cognitive impairment. The altered FC of hippocampal subfields was mainly located in the inferior parietal lobule (IPL) and cerebellum. Furthermore, the degree of the functional

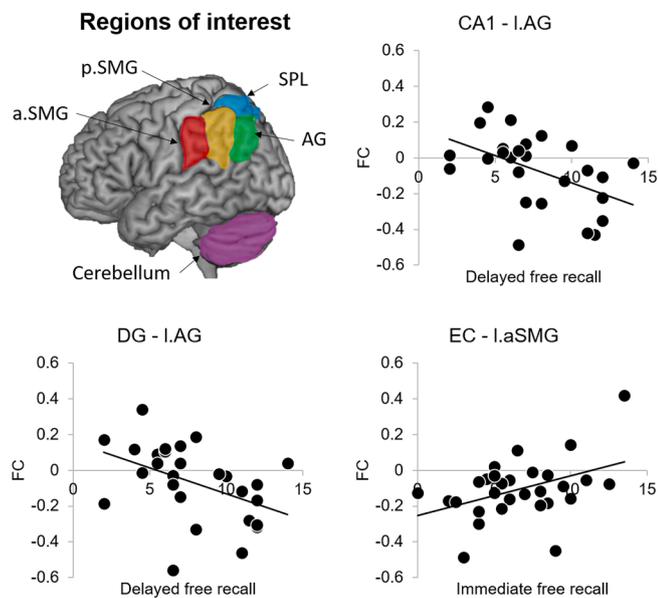

Fig. 4. The relationship between the functional connectivity of hippocampal subfields and memory function in the patients. aSMG: anterior supramarginal gyrus, pSMG: posterior supramarginal gyrus, AG: angular gyrus, SPL: superior parietal lobe.

connectivity changes between the hippocampal subfields and IPL was associated with post-stroke cognitive impairment involving memory. These findings provide novel insights into our understanding of cognitively impaired patients following an ischemic stroke (post-stroke cognitive impairment), as compared with age-matched healthy controls.

The novel finding of the current study is decreased FC between the hippocampal subfields and IPL (supramarginal gyrus: SMG and angular gyrus: AG) after ischemic stroke, compared with the control group. The SMG is the anterior part of the IPL and associated with visual attention (Chambers et al., 2004; Stevens et al., 2005), working memory (Sommer et al., 2006; Uncapher and Wagner, 2009), motion perception (Martinez-Trujillo et al., 2007), and, phonological (Humphreys and Ralph, 2015; Oberhuber et al., 2016) and semantic processing (Price, 2010; Raposo et al., 2006). Stroke patients with left SMG lesions demonstrated impairments in their verbal memory function (Beeson et al., 1993; Caplan et al., 1995). A study with amnesic MCI patients investigated the hippocampal FC compared to controls and reported altered hippocampal FC in frontal, temporal, and parietal lobe such as the SMG (Bai et al., 2009). Similarly, we found that post-stroke memory impairment was associated with functional connectivity alterations between the hippocampal subfields and SMG. These hippocampal FC changes might be the early sign of functional abnormalities in the episodic memory system (Bai et al., 2009). Furthermore, the patients in our cohort with more decoupling in the hippocampus-SMG FC performed worse in immediate free recall when compared with the control group. Our findings suggest that the dysfunctional relationship between the hippocampus and SMG may contribute to post-stroke memory impairment and could be a potential neural marker during subacute ischaemic stroke.

AG is the posterior part of the IPL and a cross-modal hub (Grayson et al., 2014; Seghier, 2013) supported by its widespread structural and functional connection with various brain regions (Seghier et al., 2010). Thus, the function of the AG is diverse ranging from attention, spatial cognition, language, semantic processing, and social cognition to episodic memory (Binder et al., 2009; Humphreys and Ralph, 2015; Price et al., 2015; Seghier, 2013; Vincent et al., 2006). In addition, functional connection of the AG reveals that the AG is a key region of the default mode network (DMN) as well as a connector hub across the DMN, salience, executive control, and attention networks (Humphreys et al., 2015; Igelstrom and Graziano, 2017; Xu et al., 2016). Newhart et

al (2012) studied patients with acute ischemia and showed the working memory deficit in the patients with the AG lesion. Transcranial magnetic stimulation (TMS) studies also demonstrated the causal role of the left AG in episodic memory by delivering inhibitory protocols over the left AG (e.g., temporarily disrupting ongoing processing at the target brain region) (Bonnici et al., 2018; Thakral et al., 2017). Another study of post-stroke cognitive impairment (Tuladhar et al., 2013) reported a decreased connectivity within the DMN including the hippocampus compared to controls. Snaphaan et al (2009) examined the working memory function in stroke patients and reported that hippocampal activation was reduced during 2-back working memory task. These findings highlight the role of the AG and the interaction between the hippocampus and AG in episodic memory function. Similarly, we found that patients with ischaemic stroke had lower FC between the hippocampal subfields and AG. Further, the degree of memory impairment after stroke correlated with the level of the FC alterations. Taken together, our findings suggest the dysfunctional connectivity of hippocampus underlying memory impairment after ischemic stroke.

Emerging evidence from functional neuroimaging, neurophysiology and computational modelling supports the importance of interaction between the hippocampus, medial temporal cortex, IPL, precuneus, and prefrontal cortex for memory function (Clower et al., 2001; Cooper and Ritchey, 2019; Geib et al., 2017; King et al., 2015; Simons and Spiers, 2003). Any lesion or disconnection in this network may result in memory dysfunction, which can be found in stroke and dementia patients (Bai et al., 2009; Beeson et al., 1993; Caplan et al., 1995; den Heijer et al., 2010; Elcombe et al., 2014; La Joie et al., 2014; Newhart et al., 2012; Snaphaan et al., 2009; Tuladhar et al., 2013). Here, our study highlights the decreased hippocampal-IPL connectivity related to memory deficits in post-stroke cognitive impairment.

We found an increased FC between the hippocampal subfields and cerebellum. The cerebellum has been related to motor control, cognition, and emotion (Glickstein, 2007; Strick et al., 2009). Furthermore, the cerebellum is involved in storing formed memory, and known to show an increased activation during memory tasks (Groussard et al., 2010; Kuper et al., 2016). Cerebellar-hippocampal interaction is associated with various cognitive functions such as spatial and temporal processing (For a review, see Yu and Krook-Magnuson, 2015) and a few studies have reported increased cerebellar-hippocampal FC during a finger tapping task (Onuki et al., 2015), eye blink conditioning (Singer, 1999), and spatial navigation (Rochefort et al., 2011). These studies indicate the importance of cerebellum and the cerebellar-hippocampal connection for cognitive tasks. Previously, Yang et al (Yang et al., 2014) showed increased hippocampal FC with insula, medial frontal gyrus, superior temporal gyrus, and cerebellum in patients with unilateral infarction of the basal ganglia. Thus, the enhanced hippocampal-cerebellar FC in our study might be driven from a potential compensatory mechanism after ischaemic stroke.

Several limitations in this study need to be considered. First, the patients differed from the controls in sex and years of education. Although we included them as covariates in all of our analysis, future studies are required with better matched and higher number of healthy controls. Second, the patients had higher depression score than the controls. The post-stroke depression has been reported to alter FC in the DMN, cognitive control network and affective network (Lassalle-Lagadee et al., 2012; Zhang et al., 2018). To confirm our findings, we re-analysed our data with HADS depression scores as an additional covariate. The results replicated our initial findings – the decreased hippocampal-IPL connectivity and the increased hippocampal-cerebellum connectivity in the patients. Thus, our results were not affected by the depression in the patient group. The inclusion of patients with a left, right, or bilateral lesion is another limitation of our study. Lesion location is an important factor to determine outcome after stroke (Beloosesky et al., 1995). As language functions are lateralized to the left hemisphere, damage to classic perisylvian language areas of the left hemisphere shows considerable language impairment (Damasio, 1992).

To examine the effect of the laterality of the lesions, we re-analysed our data with the lesion site as a covariate and the results replicated our original findings. Although our results were not influenced by the lesion location, future studies are needed to elucidate the relationship between the lesion location, cognitive impairment, and functional connectivity in ischemic stroke. Further, we did not consider the effects of hemodynamic changes caused by stroke. As FC changes may reflect altered hemodynamic responses following stroke (Siegel et al., 2016; Zhao et al., 2018), our results should be interpreted cautiously.

Clinically, our finding could contribute to the identification of patients with post-stroke cognitive impairment due to the altered hippocampal FC patterns, before emerging irreversible hippocampal atrophy. It might have significant implications in diagnostics because a large proportion of stroke patients with cognitive impairment are at increased risk of delayed hippocampal atrophy and developing post-stroke dementia (Rockwood et al., 2000; Wentzel et al., 2001), which is three times higher than the risk of a recurrent stroke (Yokota et al., 2004).

Funding

AAH was the Principal Investigator of the Hippocampal Pathology in Post-Stroke Cognitive Impairment (HiPPSCI) Study (Co-Investigators: PR, DPA, MW, Don Sims, Sissi Ispoglou, Vijay Sawlani, and Tom Hayton). The study received funding from the Stroke Association, UK (TSA PGF 2016–02) awarded to RL for her PhD that was supervised by PR and AAH. HiPPSCI was co-funded by the Midland Neurosciences Teaching and Research Fund. AAH is currently funded by the Medical Research Council, UK (grant MR/T005580/1)

CRediT authorship contribution statement

JeYoung Jung: Data curation, Formal analysis, Investigation, Methodology, Visualization, Writing - original draft, Writing - review & editing. **Rosanna Laverick:** Conceptualization, Data curation, Investigation, Writing - original draft, Writing - review & editing. **Kurdow Nader:** Methodology, Formal analysis, Writing - review & editing. **Thomas Brown:** Methodology, Formal analysis, Visualization. **Haley Morris:** Methodology, Formal analysis. **Martin Wilson:** Methodology. **Dorothee P. Auer:** Conceptualization, Writing - original draft, Writing - review & editing. **Pia Rotshtein:** Conceptualization, Investigation, Writing - original draft, Writing - review & editing. **Akram A. Hosseini:** Conceptualization, Formal analysis, Investigation, Writing - original draft, Writing - review & editing.

Declaration of Competing Interest

The authors declare that they have no known competing financial interests or personal relationships that could have appeared to influence the work reported in this paper.

Acknowledgement

We would like to acknowledge study co-investigators not listed as co-authors, the research nurses at Sandwell General Hospital and Queen Elizabeth Hospital Birmingham, and the Birmingham University Imaging Centre (now the Centre for Human Brain Health) for supporting the study. Additionally, Rachel Evans and students; Emily Todd and Alicia Northall for the support in data collection.

Appendix A. Supplementary data

Supplementary data to this article can be found online at <https://doi.org/10.1016/j.nicl.2021.102742>.

References

- Al-Qazzaz, N.K., Ali, S.H., Ahmad, S.A., Islam, S., Mohamad, K., 2014. Cognitive impairment and memory dysfunction after a stroke diagnosis: a post-stroke memory assessment. *Neuropsychiatr Dis Treat* 10, 1677–1691.
- Amunts, K., Kedo, O., Kindler, M., Pieperhoff, P., Mohlberg, H., Shah, N.J., Habel, U., Schneider, F., Zilles, K., 2005. Cytoarchitectonic mapping of the human amygdala, hippocampal region and entorhinal cortex: intersubject variability and probability maps. *Anat Embryol (Berl)* 210, 343–352.
- Anderson, J.S., Druzgal, T.J., Lopez-Larson, M., Jeong, E.K., Desai, K., Yurgelun-Todd, D., 2011. Network anticorrelations, global regression, and phase-shifted soft tissue correction. *Hum Brain Mapp* 32, 919–934.
- Ashburner, J., 2007. A fast diffeomorphic image registration algorithm. *Neuroimage* 38, 95–113.
- Bai, F., Zhang, Z., Watson, D.R., Yu, H., Shi, Y., Yuan, Y., Zang, Y., Zhu, C., Qian, Y., 2009. Abnormal functional connectivity of hippocampus during episodic memory retrieval processing network in amnesic mild cognitive impairment. *Biol Psychiatry* 65, 951–958.
- Baldassarre, A., Ramsey, L.E., Siegel, J.S., Shulman, G.L., Corbetta, M., 2016. Brain connectivity and neurological disorders after stroke. *Curr Opin Neurol* 29, 706–713.
- Barnes, J., Ourselin, S., Fox, N.C., 2009. Clinical application of measurement of hippocampal atrophy in degenerative dementias. *Hippocampus* 19, 510–516.
- Beeson, P.M., Bayles, K.A., Rubens, A.B., Kaszniak, A.W., 1993. Memory impairment and executive control in individuals with stroke-induced aphasia. *Brain Lang* 45, 253–275.
- Beloosesky, Y., Streifler, J.Y., Burstin, A., Grinblat, J., 1995. The importance of brain infarct size and location in predicting outcome after stroke. *Age Ageing* 24, 515–518.
- Berron, D., Schutze, H., Maass, A., Cardenas-Blanco, A., Kuijf, H.J., Kumaran, D., Duzel, E., 2016. Strong Evidence for Pattern Separation in Human Dentate Gyrus. *J Neurosci* 36, 7569–7579.
- Bickerton, W.L., Demeyere, N., Francis, D., Kumar, V., Remoundou, M., Balani, A., Harris, L., Williamson, J., Lau, J.K., Samson, D., Ridloch, M.J., Humphreys, G.W., 2015. The BCos cognitive profile screen: Utility and predictive value for stroke. *Neuropsychology* 29, 638–648.
- Binder, J.R., Desai, R.H., Graves, W.W., Conant, L.L., 2009. Where is the semantic system? A critical review and meta-analysis of 120 functional neuroimaging studies. *Cereb Cortex* 19, 2767–2796.
- Bird, C.M., Burgess, N., 2008. The hippocampus and memory: insights from spatial processing. *Nat Rev Neurosci* 9, 182–194.
- Blum, S., Luchsinger, J.A., Manly, J.J., Schupf, N., Stern, Y., Brown, T.R., DeCarli, C., Small, S.A., Mayeux, R., Brickman, A.M., 2012. Memory after silent stroke: hippocampus and infarcts both matter. *Neurology* 78, 38–46.
- Bonnici, H.M., Cheke, L.G., Green, D.A.E., FitzGerald, T., Simons, J.S., 2018. Specifying a Causal Role for Angular Gyrus in Autobiographical Memory. *J Neurosci* 38, 10438–10443.
- Campbell, B.C.V., De Silva, D.A., Macleod, M.R., Coutts, S.B., Schwamm, L.H., Davis, S.M., Donnan, G.A., 2019. Ischaemic stroke. *Nat Rev Dis Primers* 5, 70.
- Caplan, D., Gow, D., Makris, N., 1995. Analysis of lesions by MRI in stroke patients with acoustic-phonetic processing deficits. *Neurology* 45, 293–298.
- Carter, A.R., Astafiev, S.V., Lang, C.E., Connor, L.T., Rengachary, J., Strube, M.J., Pope, D.L., Shulman, G.L., Corbetta, M., 2010. Resting interhemispheric functional magnetic resonance imaging connectivity predicts performance after stroke. *Ann Neurol* 67, 365–375.
- Chambers, C.D., Payne, J.M., Stokes, M.G., Mattingley, J.B., 2004. Fast and slow parietal pathways mediate spatial attention. *Nat. Neurosci.* 7, 217–218.
- Chen, G., Ward, B.D., Xie, C., Li, W., Wu, Z., Jones, J.L., Franczak, M., Antuono, P., Li, S.J., 2011. Classification of Alzheimer disease, mild cognitive impairment, and normal cognitive status with large-scale network analysis based on resting-state functional MR imaging. *Radiology* 259, 213–221.
- Clower, D.M., West, R.A., Lynch, J.C., Strick, P.L., 2001. The inferior parietal lobule is the target of output from the superior colliculus, hippocampus, and cerebellum. *J Neurosci* 21, 6283–6291.
- Cooper, R.A., Ritchey, M., 2019. Cortico-hippocampal network connections support the multidimensional quality of episodic memory. *Elife* 8.
- Damasio, A.R., 1992. Aphasia. *N Engl J Med* 326, 531–539.
- den Heijer, T., van der Lijn, F., Koudstaal, P.J., Hofman, A., van der Lugt, A., Krestin, G.P., Niessen, W.J., Breteler, M.M., 2010. A 10-year follow-up of hippocampal volume on magnetic resonance imaging in early dementia and cognitive decline. *Brain* 133, 1163–1172.
- Eickhoff, S.B., Stephan, K.E., Mohlberg, H., Grefkes, C., Fink, G.R., Amunts, K., Zilles, K., 2005. A new SPM toolbox for combining probabilistic cytoarchitectonic maps and functional imaging data. *Neuroimage* 25, 1325–1335.
- Elcombe, E.L., Lagopoulos, J., Mowszowski, L., Diamond, K., Paradise, M., Hickie, I.B., Lewis, S.J., Naismith, S.L., 2014. Clinical and Cognitive Correlates of Structural Hippocampal Change in “At-Risk” Older Adults. *J Geriatr Psychiatry Neurol* 27, 67–76.
- Fish, J., 2011. Rankin Scale. Springer, New York, NY.
- Friston, K.J., Williams, S., Howard, R., Frackowiak, R.S., Turner, R., 1996. Movement-related effects in fMRI time-series. *Magn Reson Med* 35, 346–355.
- Garrity, A.G., Pearlson, G.D., McKiernan, K., Lloyd, D., Kiehl, K.A., Calhoun, V.D., 2007. Aberrant “default mode” functional connectivity in schizophrenia. *Am J Psychiatry* 164, 450–457.
- Geib, B.R., Stanley, M.L., Dennis, N.A., Woldorff, M.G., Cabeza, R., 2017. From hippocampus to whole-brain: The role of integrative processing in episodic memory retrieval. *Hum Brain Mapp* 38, 2242–2259.

- Gemmell, E., Bosomworth, H., Allan, L., Hall, R., Khundakar, A., Oakley, A.E., Deramecourt, V., Polvikoski, T.M., O'Brien, J.T., Kalaria, R.N., 2012. Hippocampal neuronal atrophy and cognitive function in delayed poststroke and aging-related dementias. *Stroke* 43, 808–814.
- Glickstein, M., 2007. What does the cerebellum really do? *Curr Biol* 17, R824–827.
- Golestani, A.M., Tymchuk, S., Demchuk, A., Goodyear, B.G., Group, V.-S., 2013. Longitudinal evaluation of resting-state fMRI after acute stroke with hemiparesis. *Neurorehabil Neural Repair* 27, 153–163.
- Gorelick, P.B., Scuteri, A., Black, S.E., Decarli, C., Greenberg, S.M., Iadecola, C., Launer, L.J., Laurent, S., Lopez, O.L., Nyenhuis, D., Petersen, R.C., Schneider, J.A., Tzourio, C., Arnett, D.K., Bennett, D.A., Chui, H.C., Higashida, R.T., Lindquist, R., Nilsson, P.M., Roman, G.C., Sellke, F.W., Seshadri, S., Council, A.H.A.S., C.o.E., Prevention, C.o.C.N.C.o.C.R., Intervention, Council on Cardiovascular, S., Anesthesia., 2011. Vascular contributions to cognitive impairment and dementia: a statement for healthcare professionals from the american heart association/american stroke association. *Stroke* 42, 2672–2713.
- Grayson, D.S., Ray, S., Carpenter, S., Iyer, S., Dias, T.G., Stevens, C., Nigg, J.T., Fair, D.A., 2014. Structural and functional rich club organization of the brain in children and adults. *PLoS ONE* 9, e88297.
- Grefkes, C., Fink, G.R., 2011. Reorganization of cerebral networks after stroke: new insights from neuroimaging with connectivity approaches. *Brain* 134, 1264–1276.
- Grefkes, C., Fink, G.R., 2014. Connectivity-based approaches in stroke and recovery of function. *Lancet Neurol* 13, 206–216.
- Greicius, M.D., Flores, B.H., Menon, V., Glover, G.H., Solvason, H.B., Kenna, H., Reiss, A.L., Schlagberg, A.F., 2007. Resting-state functional connectivity in major depression: abnormally increased contributions from subgenual cingulate cortex and thalamus. *Biol Psychiatry* 62, 429–437.
- Grossard, M., Viader, F., Hubert, V., Landeau, B., Abbas, A., Desgranges, B., Eustache, F., Platel, H., 2010. Musical and verbal semantic memory: two distinct neural networks? *Neuroimage* 49, 2764–2773.
- Henry, J.D., Crawford, J.R., 2004. A meta-analytic review of verbal fluency performance following focal cortical lesions. *Neuropsychology* 18, 284–295.
- Herbert, V., Brookes, R.L., Markus, H.S., Morris, R.G., 2014. Verbal fluency in cerebral small vessel disease and Alzheimer's disease. *J Int Neuropsychol Soc* 20, 413–421.
- Hodgetts, C.J., Voets, N.L., Thomas, A.G., Clare, S., Lawrence, A.D., Graham, K.S., 2017. Ultra-High-Field fMRI Reveals a Role for the Subiculum in Scene Perceptual Discrimination. *J Neurosci* 37, 3150–3159.
- Humphreys, G., Bickerton, W.-L., Samson, D., Riddoch, M., 2012. BCos Cognition Screen. Psychology Press, Hove, England.
- Humphreys, G.F., Hoffman, P., Visser, M., Binney, R.J., Lambon Ralph, M.A., 2015. Establishing task- and modality-dependent dissociations between the semantic and default mode networks. *Proc Natl Acad Sci U S A* 112, 7857–7862.
- Humphreys, G.F., Ralph, M.A., 2015. Fusion and Fission of Cognitive Functions in the Human Parietal Cortex. *Cereb. Cortex* 25, 3547–3560.
- Igelstrom, K.M., Graziano, M.S.A., 2017. The inferior parietal lobule and temporoparietal junction: A network perspective. *Neuropsychologia* 105, 70–83.
- King, D.R., de Chastelaine, M., Elward, R.L., Wang, T.H., Rugg, M.D., 2015. Recollection-related increases in functional connectivity predict individual differences in memory accuracy. *J Neurosci* 35, 1763–1772.
- Kroll, H., Zaharchuk, G., Christen, T., Heit, J.J., Iv, M., 2017. Resting-State BOLD MRI for Perfusion and Ischemia. *Top Magn Reson Imaging* 26, 91–96.
- Kuper, M., Kaschani, P., Thurling, M., Stefanescu, M.R., Burciu, R.G., Gorick, S., Maderwald, S., Ladd, M.E., Hautzel, H., Timmann, D., 2016. Cerebellar fMRI Activation Increases with Increasing Working Memory Demands. *Cerebellum* 15, 322–335.
- La Joie, R., Landeau, B., Perrotin, A., Bejanin, A., Egret, S., Pelerin, A., Mezenge, F., Belliard, S., de La Sayette, V., Eustache, F., Desgranges, B., Chetelat, G., 2014. Intrinsic connectivity identifies the hippocampus as a main crossroad between Alzheimer's and semantic dementia-targeted networks. *Neuron* 81, 1417–1428.
- Lassalle-Lagadec, S., Sibon, I., Dilharreguy, B., Renou, P., Fleury, O., Allard, M., 2012. Subacute default mode network dysfunction in the prediction of post-stroke depression severity. *Radiology* 264, 218–224.
- Lee, M.H., Smyser, C.D., Shimony, J.S., 2013. Resting-state fMRI: a review of methods and clinical applications. *AJNR Am J Neuroradiol* 34, 1866–1872.
- Lezak, M.D., 1976. *Neuropsychological assessment*. Oxford University Press, New York.
- Lv, Y., Li, L., Song, Y., Han, Y., Zhou, C., Zhou, D., Zhang, F., Xue, Q., Liu, J., Zhao, L., Zhang, C., Han, X., 2019. The Local Brain Abnormalities in Patients With Transient Ischemic Attack: A Resting-State fMRI Study. *Front Neurosci* 13, 24.
- Mahoney, F.I., Barthel, D.W., 1965. Functional Evaluation: The Barthel Index. *Md State Med J* 14, 61–65.
- Martinez-Trujillo, J.C., Cheyne, D., Gaetz, W., Simine, E., Tsotsos, J.K., 2007. Activation of area MT/V5 and the right inferior parietal cortex during the discrimination of transient direction changes in translational motion. *Cereb Cortex* 17, 1733–1739.
- Mueller, S.G., Laxer, K.D., Scanlon, C., Garcia, P., McMullen, W.J., Loring, D.W., Meador, K.J., Weiner, M.W., 2012. Different structural correlates for verbal memory impairment in temporal lobe epilepsy with and without mesial temporal lobe sclerosis. *Hum Brain Mapp* 33, 489–499.
- Nasreddine, Z.S., Phillips, N.A., Bedirian, V., Charbonneau, S., Whitehead, V., Collin, I., Cummings, J.L., Chertkow, H., 2005. The Montreal Cognitive Assessment, MoCA: a brief screening tool for mild cognitive impairment. *J Am Geriatr Soc* 53, 695–699.
- Neunuebel, J.P., Knierim, J.J., 2014. CA3 retrieves coherent representations from degraded input: direct evidence for CA3 pattern completion and dentate gyrus pattern separation. *Neuron* 81, 416–427.
- Newhart, M., Trupe, L.A., Gomez, Y., Cloutman, L., Molitoris, J.J., Davis, C., Leigh, R., Gottesman, R.F., Race, D., Hillis, A.E., 2012. Asyntactic comprehension, working memory, and acute ischemia in Broca's area versus angular gyrus. *Cortex* 48, 1288–1297.
- Oberhuber, M., Hope, T.M.H., Seghier, M.L., Parker Jones, O., Prejawa, S., Green, D.W., Price, C.J., 2016. Four Functionally Distinct Regions in the Left Supramarginal Gyrus Support Word Processing. *Cereb Cortex* 26, 4212–4226.
- Onuki, Y., Van Someren, E.J., De Zeeuw, C.I., Van der Werf, Y.D., 2015. Hippocampal-cerebellar interaction during spatio-temporal prediction. *Cereb Cortex* 25, 313–321.
- Ovadia-Caro, S., Margulies, D.S., Villringer, A., 2014. The value of resting-state functional magnetic resonance imaging in stroke. *Stroke* 45, 2818–2824.
- Pan, X., Chen, H., Bickerton, W.L., Lau, J.K., Kong, A.P., Rotshtein, P., Guo, A., Hu, J., Humphreys, G.W., 2015. Preliminary findings on the reliability and validity of the Cantonese Birmingham Cognitive Screen in patients with acute ischemic stroke. *Neuropsychiatr Dis Treat* 11, 2377–2390.
- Power, J.D., Mitra, A., Laumann, T.O., Snyder, A.Z., Schlaggar, B.L., Petersen, S.E., 2014. Methods to detect, characterize, and remove motion artifact in resting state fMRI. *Neuroimage* 84, 320–341.
- Price, A.R., Bonner, M.F., Peelle, J.E., Grossman, M., 2015. Converging evidence for the neuroanatomic basis of combinatorial semantics in the angular gyrus. *J Neurosci* 35, 3276–3284.
- Price, C.J., 2010. The anatomy of language: a review of 100 fMRI studies published in 2009. *Year in Cognitive Neuroscience* 2010 (1191), 62–88.
- Puig, J., Blasco, G., Alberich-Bayarri, A., Schlaug, G., Deco, G., Biarnes, C., Navas-Marti, M., Rivero, M., Gich, J., Figueras, J., Torres, C., Daunis, I.E.P., Oramas-Requejo, C.L., Serena, J., Stinear, C.M., Kuceyeski, A., Soriano-Mas, C., Thomalla, G., Essig, M., Figley, C.R., Menon, B., Demchuk, A., Nael, K., Wintermark, M., Liebeskind, D.S., Pedraza, S., 2018. Resting-State Functional Connectivity Magnetic Resonance Imaging and Outcome After Acute Stroke. *Stroke* 49, 2353–2360.
- Raposo, A., Moss, H.E., Stamatakis, E.A., Tyler, L.K., 2006. Repetition suppression and semantic enhancement: an investigation of the neural correlates of priming. *Neuropsychologia* 44, 2284–2295.
- Rocheftort, C., Arabo, A., Andre, M., Poucet, B., Save, E., Rondi-Reig, L., 2011. Cerebellum shapes hippocampal spatial code. *Science* 334, 385–389.
- Rockwood, K., Howard, K., MacKnight, C., Darvesh, S., 1999. Spectrum of disease in vascular cognitive impairment. *Neuroepidemiology* 18, 248–254.
- Rockwood, K., Wentzel, C., Hachinski, V., Hogan, D.B., MacKnight, C., McDowell, I., 2000. Prevalence and outcomes of vascular cognitive impairment. *Vascular Cognitive Impairment Investigators of the Canadian Study of Health and Aging. Neurology* 54, 447–451.
- Rolls, E.T., Huang, C.C., Lin, C.P., Feng, J., Joliot, M., 2020. Automated anatomical labelling atlas 3. *Neuroimage* 206, 116189.
- Rosner, B.A., 2006. *Fundamentals of Biostatistics*, 6th Edn. Thomson-Brooks/Cole, Belmont, CA.
- Rossler, M., Zarski, R., Bohl, J., Ohm, T.G., 2002. Stage-dependent and sector-specific neuronal loss in hippocampus during Alzheimer's disease. *Acta Neuropathol* 103, 363–369.
- Satterthwaite, T.D., Elliott, M.A., Gerraty, R.T., Ruparel, K., Loughead, J., Calkins, M.E., Eickhoff, S.B., Hakonarson, H., Gur, R.C., Gur, R.E., Wolf, D.H., 2013. An improved framework for confound regression and filtering for control of motion artifact in the preprocessing of resting-state functional connectivity data. *Neuroimage* 64, 240–256.
- Seghier, M.L., 2013. The angular gyrus: multiple functions and multiple subdivisions. *Neuroscientist* 19, 43–61.
- Seghier, M.L., Fagan, E., Price, C.J., 2010. Functional subdivisions in the left angular gyrus where the semantic system meets and diverges from the default network. *J Neurosci* 30, 16809–16817.
- Seghier, M.L., Ramakrishnan, A., Crinion, J., Leff, A.P., Price, C.J., 2008. Lesion identification using unified segmentation-normalisation models and fuzzy clustering. *Neuroimage* 41, 1253–1266.
- Sehm, B., Schafer, A., Kipping, J., Margulies, D., Conde, V., Taubert, M., Villringer, A., Ragert, P., 2012. Dynamic modulation of intrinsic functional connectivity by transcranial direct current stimulation. *J Neurophysiol* 108, 3253–3263.
- Siegel, J.S., Snyder, A.Z., Ramsey, L., Shulman, G.L., Corbetta, M., 2016. The effects of hemodynamic lag on functional connectivity and behavior after stroke. *J Cereb Blood Flow Metab* 36, 2162–2176.
- Simons, J.S., Spiers, H.J., 2003. Prefrontal and medial temporal lobe interactions in long-term memory. *Nat Rev Neurosci* 4, 637–648.
- Singer, W., 1999. Neuronal synchrony: a versatile code for the definition of relations? *Neuron* 24 (49–65), 111–125.
- Snaphaan, L., de Leeuw, F.E., 2007. Poststroke memory function in nondemented patients: a systematic review on frequency and neuroimaging correlates. *Stroke* 38, 198–203.
- Snaphaan, L., Rijpkema, M., van Uden, I., Fernandez, G., de Leeuw, F.E., 2009. Reduced medial temporal lobe functionality in stroke patients: a functional magnetic resonance imaging study. *Brain* 132, 1882–1888.
- Sommer, T., Rose, M., Buchel, C., 2006. Dissociable parietal systems for primacy and subsequent memory effects. *Neurobiol Learn Mem* 85, 243–251.
- Stevens, M.C., Calhoun, V.D., Kiehl, K.A., 2005. Hemispheric differences in hemodynamics elicited by auditory oddball stimuli. *Neuroimage* 26, 782–792.
- Strick, P.L., Dum, R.P., Fiez, J.A., 2009. Cerebellum and nonmotor function. *Annu Rev Neurosci* 32, 413–434.
- Sun, Ya-wen, Quin, Lin-di, Zhou, Yan, Xu, Qun, Qian, Li-jun, Tao, Jing, Xu, Jian-rong, 2011. Abnormal functional connectivity in patients with vascular cognitive impairment, no dementia: A resting-state functional magnetic resonance imaging study. *Behav Brain Res* 223 (2), 388–394. <https://doi.org/10.1016/j.bbr.2011.05.006>.

- Thakral, P.P., Madore, K.P., Schacter, D.L., 2017. A Role for the Left Angular Gyrus in Episodic Simulation and Memory. *J Neurosci* 37, 8142–8149.
- Thompson, R.F., Kim, J.J., 1996. Memory systems in the brain and localization of a memory. *Proc Natl Acad Sci U S A* 93, 13438–13444.
- Tuladhar, A.M., Schnaahaan, L., Shumskaya, E., Rijpkema, M., Fernandez, G., Norris, D.G., de Leeuw, F.E., 2013. Default Mode Network Connectivity in Stroke Patients. *PLoS ONE* 8, e66556.
- Uncapher, M.R., Wagner, A.D., 2009. Posterior parietal cortex and episodic encoding: insights from fMRI subsequent memory effects and dual-attention theory. *Neurobiol Learn Mem* 91, 139–154.
- Vanhaudenhuyse, A., Noirhomme, Q., Tshibanda, L.J., Bruno, M.A., Boveroux, P., Schnakers, C., Soddu, A., Perlbarg, V., Ledoux, D., Brichant, J.F., Moonen, G., Maquet, P., Greicius, M.D., Laureys, S., Boly, M., 2010. Default network connectivity reflects the level of consciousness in non-communicative brain-damaged patients. *Brain* 133, 161–171.
- Vincent, J.L., Snyder, A.Z., Fox, M.D., Shannon, B.J., Andrews, J.R., Raichle, M.E., Buckner, R.L., 2006. Coherent spontaneous activity identifies a hippocampal-parietal memory network. *J Neurophysiol* 96, 3517–3531.
- Wang, L., Yu, C., Chen, H., Qin, W., He, Y., Fan, F., Zhang, Y., Wang, M., Li, K., Zang, Y., Woodward, T.S., Zhu, C., 2010. Dynamic functional reorganization of the motor execution network after stroke. *Brain* 133, 1224–1238.
- Weissenbacher, A., Kasess, C., Gerstl, F., Lanzenberger, R., Moser, E., Windischberger, C., 2009. Correlations and anticorrelations in resting-state functional connectivity MRI: a quantitative comparison of preprocessing strategies. *Neuroimage* 47, 1408–1416.
- Wentzel, C., Rockwood, K., MacKnight, C., Hachinski, V., Hogan, D.B., Feldman, H., Ostbye, T., Wolfson, C., Gauthier, S., Verreault, R., McDowell, I., 2001. Progression of impairment in patients with vascular cognitive impairment without dementia. *Neurology* 57, 714–716.
- Werden, E., Cumming, T., Li, Q., Bird, L., Veldsman, M., Pardoe, H.R., Jackson, G., Donnan, G.A., Brodtmann, A., 2017. Structural MRI markers of brain aging early after ischemic stroke. *Neurology* 89, 116–124.
- Wolf, P.A., Abbott, R.D., Kannel, W.B., 1991. Atrial fibrillation as an independent risk factor for stroke: the Framingham Study. *Stroke* 22, 983–988.
- Xu, Y., Lin, Q., Han, Z., He, Y., Bi, Y., 2016. Intrinsic functional network architecture of human semantic processing: Modules and hubs. *Neuroimage* 132, 542–555.
- Yan, C.G., Wang, X.D., Zuo, X.N., Zang, Y.F., 2016. DPABI: Data Processing & Analysis for (Resting-State) Brain Imaging. *Neuroinformatics* 14, 339–351.
- Yang, S., Jiang, C., Ye, H., Tao, J., Huang, J., Gao, Y., Lin, Z., Chen, L., 2014. Effect of integrated cognitive therapy on hippocampal functional connectivity patterns in stroke patients with cognitive dysfunction: a resting-state fMRI study. *Evid Based Complement Alternat Med* 2014, 962304.
- Yokota, C., Minematsu, K., Hasegawa, Y., Yamaguchi, T., 2004. Long-term prognosis, by stroke subtypes, after a first-ever stroke: a hospital-based study over a 20-year period. *Cerebrovasc Dis* 18, 111–116.
- Yu, W., Krook-Magnuson, E., 2015. Cognitive Collaborations: Bidirectional Functional Connectivity Between the Cerebellum and the Hippocampus. *Front Syst Neurosci* 9, 177.
- Zhang, D., Raichle, M.E., 2010. Disease and the brain's dark energy. *Nat Rev Neurol* 6, 15–28.
- Zhang, H.Y., Wang, S.J., Liu, B., Ma, Z.L., Yang, M., Zhang, Z.J., Teng, G.J., 2010. Resting brain connectivity: changes during the progress of Alzheimer disease. *Radiology* 256, 598–606.
- Zhang, P., Wang, J., Xu, Q., Song, Z., Dai, J., Wang, J., 2018. Altered functional connectivity in post-ischemic stroke depression: A resting-state functional magnetic resonance imaging study. *Eur J Radiol* 100, 156–165.
- Zhao, Y., Lambon Ralph, M.A., Halai, A.D., 2018. Relating resting-state hemodynamic changes to the variable language profiles in post-stroke aphasia. *Neuroimage Clin* 20, 611–619.
- Zheng, X., Sun, L., Yin, D., Jia, J., Zhao, Z., Jiang, Y., Wang, X., Wu, J., Gong, J., Fan, M., 2016. The plasticity of intrinsic functional connectivity patterns associated with rehabilitation intervention in chronic stroke patients. *Neuroradiology* 58, 417–427.
- Zhou, J., Greicius, M.D., Gennatas, E.D., Growdon, M.E., Jang, J.Y., Rabinovici, G.D., Kramer, J.H., Weiner, M., Miller, B.L., Seeley, W.W., 2010. Divergent network connectivity changes in behavioural variant frontotemporal dementia and Alzheimer's disease. *Brain* 133, 1352–1367.
- Zhou, Y., Liang, M., Tian, L., Wang, K., Hao, Y., Liu, H., Liu, Z., Jiang, T., 2007. Functional disintegration in paranoid schizophrenia using resting-state fMRI. *Schizophr. Res.* 97, 194–205.
- Zigmond, A.S., Snaith, R.P., 1983. The hospital anxiety and depression scale. *Acta Psychiatr Scand* 67, 361–370.